

PROF. TORU BEPPU (Orcid ID : 0000-0001-9046-0454)

DR. KATSUNORI SAKAMOTO (Orcid ID : 0000-0002-6431-0011)

DR. YASUHISA MORI (Orcid ID : 0000-0001-9928-3933)

DR. KOJI ASAI (Orcid ID : 0000-0002-4068-3622)

DR. TEIJIRO HIRASHITA (Orcid ID : 0000-0002-0252-0494)

DR. TAIZO HIBI (Orcid ID : 0000-0002-6867-228X)

DR. SUSUMU HIJIOKA (Orcid ID : 0000-0002-0394-6876)

PROF. HO-SEONG HAN (Orcid ID : 0000-0001-9659-1260)

PROF. YOO-SEOK YOON (Orcid ID : 0000-0001-7621-8557)

Article type : Guideline

Clinical practice guidelines for the management of liver metastases from extrahepatic primary cancers 2021

Masakazu Yamamoto 1), Masahiro Yoshida 2), Junji Furuse 3), Keiji Sano 4), Masayuki Ohtsuka 5), Shingo Yamashita 1), Toru Beppu 6), Yukio Iwashita 7), Keita Wada 4), Takako Eguchi Nakajima 8,9), Katsunori Sakamoto 10), Koichi Hayano 11), Yasuhisa Mori 12), Koji Asai 13), Ryusei Matsuyama 14), Teijiro Hirashita 7), Taizo Hibi 15), Nozomu Sakai 5), Tsutomu Tabata 16), Hisato Kawakami 17), Hiroyuki Takeda 8), Takuro Mizukami 8), Masato Ozaka 18), Makoto Ueno 19), Yoichi Naito 20), Naohiro Okano 3), Takayuki Ueno 21), Susumu Hijioka 22), Satoru Shikata 23), Tomohiko Ukai 24),

This article has been accepted for publication and undergone full peer review but has not been through the copyediting, typesetting, pagination and proofreading process, which may lead to differences between this version and the [Version of Record](#). Please cite this article as [doi: 10.1002/JHBP.868](#)

This article is protected by copyright. All rights reserved

Steven Strasberg 25), Michael G. Sarr 26), Palepu Jagannath 27), Tsann-Long Hwang 28), Ho-Seong Han 29), Yoo-Seok Yoon 29), Hee Jung Wang 30), Shao-Ciao Luo 31), Rene Adam 32), Mariano Gimenez 33), Olivier Scatton 34), Do-Youn Oh 35), Tadahiro Takada 4)

- 1) Department of Surgery, Institute of Gastroenterology, Tokyo Women's Medical University, Tokyo, Japan
- 2) Department of Hemodialysis and Surgery, International University of Health and Welfare Ichikawa Hospital, Chiba Japan
- 3) Department of Medical Oncology, Kyorin University Faculty of Medicine, Mitaka, Japan
- 4) Department of Surgery, Teikyo University School of Medicine, Tokyo, Japan
- 5) Department of General Surgery, Graduate School of Medicine, Chiba University, Chiba, Japan
- 6) Department of Surgery, Yamaga City Medical Center, Kumamoto, Japan
- 7) Department of Gastroenterological and Pediatric Surgery, Oita University Faculty of Medicine, Oita, Japan
- 8) Department of Clinical Oncology, St. Marianna University School of Medicine, Kawasaki, Japan
- 9) Kyoto Innovation Center for Next Generation Clinical Trials and iPS Cell Therapy, Kyoto University Hospital, Kyoto, Japan
- 10) Department of Hepato-Biliary-Pancreatic and Breast Surgery, Ehime University Graduate School of Medicine, Ehime, Japan
- 11) Department of Frontier Surgery, Graduate School of Medicine, Chiba University, Chiba, Japan
- 12) Department of Surgery and Oncology, Graduate School of Medical Sciences, Kyushu University, Fukuoka, Japan
- 13) Department of Surgery, Toho University Ohashi Medical Center, Tokyo, Japan
- 14) Department of Gastroenterological Surgery, Yokohama City University Graduate School of

Medicine, Yokohama, Japan

- 15) Department of Pediatric Surgery and Transplantation, Kumamoto University Graduate School of Medical Sciences, Kumamoto, Japan
- 16) Department of Obstetrics and Gynecology, Tokyo Women's Medical University, Tokyo, Japan
- 17) Department of Medical Oncology, Kindai University Faculty of Medicine, Osaka-Sayama, Osaka, Japan
- 18) Department of Gastroenterology, Cancer Institute Hospital of the Japanese Foundation for Cancer Research
- 19) Division of Hepatobiliary and Pancreatic Medical Oncology, Kanagawa Cancer Center, Yokohama
- 20) Department of Breast and Medical Oncology, National Cancer Center Hospital East, Kashiwa, Japan
- 21) Breast Surgical Oncology, Cancer Institute Hospital, Tokyo, Japan
- 22) Department of Hepatobiliary and Pancreatic Oncology, National Cancer Center Hospital, Tokyo, Japan
- 23) Director, Mie Prefectural Ichishi Hospital, Mie, Japan
- 24) Division of Public Health, Osaka Institute of Public Health, 1-3-69 Nakamichi, Higashinari, Osaka
- 25) Section of HPB Surgery, Department of Surgery, Washington University in St. Louis, USA
- 26) Department of Surgery, Mayo Clinic, Rochester, MN, USA
- 27) Lilavati Hospital & SL Raheja Hospital, Mumbai, India
- 28) Chang Gung University, LinKou, Taiwan
- 29) Seoul National University Bundang Hospital, Seoul National University College of Medicine, Seoul, Korea
- 30) Ajou University School of Medicine, Suwon, Korea
- 31) Taichung Veterans General Hospital, Taichung, Taiwan

32) AP HP Paul Brousse Hospital, University Paris Sud, Villejuif, France

33) Docencia Asistencia Investigación en Cirugía Invasiva Mínima Foundation, General and Minimally Invasive Surgery, University of Buenos Aires, Argentina

34) Sorbonne Université, CRSA, Department of Hepatobiliary Surgery and Liver Transplantation, APHP Pitié-Salpêtrière Hospital, Paris, France

35) Division of Medical Oncology, Department of Internal Medicine, Seoul National University Hospital Cancer Research Institute, Seoul National University College of Medicine, Seoul, Korea

Corresponding Author

Prof. Masakazu Yamamoto MD, PhD, FACS

yamamoto.masakazu@twmu.ac.jp

Department of Surgery, Institute of Gastroenterology Tokyo Women's Medical University 8-1, Kawada-cho, Shinjuku-ku, Tokyo 162-8666 Japan

tel. +81-3-3353-8111

Abstract

Background

Hepatectomy is standard treatment for colorectal liver metastases; however, it is unclear whether liver metastases from other primary cancers should be resected or not. The Japanese Society of Hepato-Biliary-Pancreatic Surgery therefore created clinical practice guidelines for the management of metastatic liver tumors.

Methods

Eight primary diseases were selected based on the number of hepatectomies performed for each malignancy per year. Clinical questions were structured in the population, intervention, comparison, and outcomes (PICO) format. Systematic reviews were performed, and the strength of recommendations and the level of quality of evidence for each clinical question were discussed and determined. The Grading of Recommendations Assessment, Development and Evaluation (GRADE) approach was used to assess evidence and make recommendations.

Results

The eight primary sites were grouped into 5 categories based on suggested indications for hepatectomy and consensus of the guidelines committee. Fourteen clinical questions were devised, covering 5 topics: (1) diagnosis, (2) operative treatment, (3) ablation therapy, (4) the eight primary diseases, and (5) systemic therapies. The grade of recommendation was strong for 1 clinical question and weak for the other 13 clinical questions. The quality of the evidence was moderate for 2 questions, low for 10, and very low for 2.

A flowchart was made to summarize the outcomes of the guidelines for the indications of hepatectomy and systemic therapy.

Conclusions

These guidelines were developed to provide useful information based on evidence in the published literature for the clinical management of liver metastases, and they could be helpful for conducting future clinical trials to provide higher-quality evidence.

Keywords: metastatic liver tumors, disappearing liver metastases, hepatectomy, systemic therapy, ablation therapy

Abbreviations: ABT: ablation therapy; CRLMs: colorectal liver metastases; CT: computed tomography; DFS: disease-free survival; DW-MRI: diffusion-weighted MRI; EOB-MRI: gadolinium-ethoxybenzyl-diethylenetriamine pentaacetic acid-enhanced MRI GCLM: gastric cancer-related liver metastases; GEP-NET: gastroenteropancreatic neuroendocrine tumor; GIST: gastrointestinal stromal tumor; GRADE: Grading of Recommendations Assessment, Development and Evaluation; HR: hepatic resection; LLR: laparoscopic liver resection; MH: major hepatectomy; MRI: magnetic resonance imaging; NET: neuroendocrine tumor; OLR: open liver resection; OS: overall survival; PICO: population, intervention, comparison, and outcomes; PSH: parenchymal-sparing hepatectomy; PSM: propensity score matching; RCT: randomized clinical trial; RFS: recurrence-free survival; TKI: tyrosine kinase inhibitor

Introduction

The liver is one of the most frequent metastatic sites for various types of cancer, and the prognosis of patients with liver metastases is generally poor. Although systemic chemotherapy is usually used for cancer patients with liver metastases, liver resection is considered if resectable liver metastases from

colorectal cancers and neuroendocrine tumors (NETs) are detected [1,2]. Many cases of hepatectomy for liver metastases from other cancers have also been reported on a national survey in Japan [3]. The major sites of primary extrahepatic malignancies for which hepatectomy was performed were gastric cancer, gastrointestinal stromal tumor (GIST), biliary tract cancer, ovarian cancer, pancreatic cancer, and breast cancer. The five-year survival in patients with liver metastases who underwent hepatectomy varied from 17% to 72%, depending on the primary site. Hepatectomy can achieve a cure or long-term survival in some patients, but various factors influence the outcome, such as the primary site, histology, and the patient's condition. Therefore, the indications for hepatectomy of liver metastases from these extrahepatic sites remain controversial, and currently there are no internationally accepted standard guidelines for the management of liver metastases.

The Japanese Society of Hepato-Biliary-Pancreatic Surgery (JSHBPS) has developed a set of international guidelines for the diagnosis and management of liver metastases from 8 primary extrahepatic malignancies: colorectal cancer, gastroenteropancreatic NET (GEP-NET), gastric cancer, GIST, biliary tract cancer, ovarian cancer, pancreatic cancer, and breast cancer. These guidelines represent the most accepted, evidence-based standard clinical practices for liver metastases at this time.

Materials and methods

JSHBPS selected 43 specialists as committee members of the guideline development project. Members selected 8 primary malignancies (colorectal cancer, gastric cancer, GIST, biliary tract cancer, ovarian cancer, breast cancer, pancreatic cancer, and GEP-NET) on the basis of the number of cases undergoing hepatectomy for liver metastases reported in the literature [3]. The committee addressed the following topics in the guidelines: (1) diagnosis, (2) operative treatment, (3) liver ablative therapy

(ABT), (4) best practice for the 8 primary extrahepatic malignancies, and (5) systemic therapy. Initially, a total of 39 clinical questions were formatted in the population, intervention, comparison or control, and outcomes (PICO) sections and systematic reviews were performed for each clinical question. Systematic literature searches of the Cochrane database and PubMed were performed for articles published from January 1, 1996, to July 31, 2018, for each clinical question. We synthesized studies to make a body of evidence after we assessed five factors: (1) Risk of bias, (2) Inconsistency, (3) Indirectness, (4) Imprecision, and (5) Publication bias [4]. The quality of evidence was defined as high (i.e., strongly confident of the estimate of effect), moderate (moderately confident), low (limited confidence), and very low (very little confidence).

The strength of recommendations was determined according to the concepts of the Grading of Recommendations, Assessment, Development, and Evaluation (GRADE) approach [4-6], and studies were classified as strong or weak by the voting of our guideline development group. We developed a recommendation grade based on the level of evidence, the balance between benefits and harms, patients' values and preferences, implications concerning cost and resources, and feasibility and acceptability of the intervention. A strong recommendation was made when votes for a strong recommendation accounted for over 70% of votes. A weak recommendation was made when votes for a weak recommendation accounted for over 70% of votes. A strong recommendation means that the desirable effects of adherence to a recommendation will clearly outweigh the undesirable effects. A weak or conditional recommendation reflects that the desirable effects of adherence to a recommendation probably will outweigh the undesirable effects [4-6]. All meta-analyses were performed using Review Manager (RevMan) Version 5.3 software (The Cochrane Collaboration, Oxford, United Kingdom). The fixed effects model and the random effects model were used. Heterogeneity was explored using the I^2 statistic, where a maximum value of 40% identified substantial heterogeneity. The risk ratio and odds ratio with corresponding 95% confidence intervals (CIs)

were assessed for categorical variables.

After consensus meetings with the committee members and international commentators, a public hearing was performed. The final version of this guideline includes 14 clinical questions and 9 future research questions (Supplementary table 1).

The PICO information for each clinical question, the details of the systemic review, and the GRADE evidence-to-decisions framework are available on the JSHBPS home page (http://www.jshbps.jp/modules/en/index.php?content_id=57)

Results and discussion

Flowchart

A flowchart was made to summarize the outcomes of the guidelines for the indications of hepatectomy and systemic therapy for liver metastases from these 8 primary sites (Fig. 1).

Group A consists of ovarian cancer (clinical question 9). The basic strategy is debulking, which can be of one of three levels of resection: complete resection (R0 resection), optimal debulking (maximum size of the remnant tumor[s] < 1 cm), or suboptimal debulking (maximum size of the remnant tumor[s] ≥ 1 cm) in order of the best postoperative prognosis. From the analysis of this clinical question, hepatectomy, even if only a substantial debulking procedure, combined with chemotherapy is recommended over chemotherapy alone for patients with liver metastases who have concomitant peritoneal dissemination with liver invasion, although the recommendation is weak [7-9].

Group B consists of GEP-NETs (clinical question 12); hepatectomy with curative intent for liver metastases associated with a G1/G2 GEP-NET is strongly recommended compared with treatment not involving a hepatectomy, because a meta-analysis of this guideline showed that patients with hepatectomy who have an R0 resection had significantly better survival and better relief of

symptoms. In some limited reports, a debulking procedure appeared to be beneficial not only for relief of symptoms but also for improved survival [10-12], but the number of patients studied was insufficient to make any reasonable, evidence-based conclusion. Therefore, GEP-NETs are classified under Group B, and a strong recommendation can be made for R0 resection, but a recommendation for a debulking procedure cannot be made at this time because of insufficient evidence. In addition, NET G3 and neuroendocrine carcinoma are excluded from clinical question 12.

Group C includes colorectal cancer and GISTs (clinical question 7). For patients with colorectal or GIST cancers with synchronous liver metastases, many papers reported that patients able to undergo a simultaneous R0 resection of the primary tumor and hepatectomy had better survival generally when adjuvant chemotherapy was also used [13,14].

Group D consists of gastric cancer (clinical question 6) and biliary tract cancer (clinical question 8). Hepatectomy for liver metastases from these primaries cannot be recommended even if an R0 resection is achievable. There may be a few exceptions, such as 3 or fewer metachronous tumors smaller than 3-5 cm developing >2 years after the resection of the primary site [15-18].

Group E comprises breast cancer (clinical question 11) and pancreatic cancer (clinical question 10). Isolated hepatic metastases are extremely rare, and hepatectomy is recommended against except for very rare situations: e.g., situations in which liver metastases develop years after the resection of the primary cancer, an R0 resection is possible, there are no extrahepatic metastases, and concomitant systemic chemotherapy appears to be effective, or in highly controlled experimental trials.

Regarding adjuvant chemotherapy after hepatectomy (clinical question 13) for colorectal cancer, 2 randomized controlled trials (RCTs) and 1 pooled analysis have been reported [19-21]. A meta-analysis of these 3 randomized, phase III trials was performed and was incorporated into this set of guidelines particularly in relation to the 5-year survival rate. The results showed that administering chemotherapy after hepatectomy for liver metastases from colorectal cancer increased the 5-year

survival rate compared with hepatectomy alone. For liver metastases from gastric cancer, no reports of RCTs were found. A meta-analysis of the 5-year survival rate was performed using data from 5 of the reported retrospective cohort studies [22-26] and incorporated into this set of guidelines; our meta-analysis showed that giving chemotherapy after hepatectomy for liver metastases from gastric cancer increased the 5-year survival rate more than hepatectomy alone.

Overall 3-year and 5-year survival rates of conversion hepatectomy, i.e., hepatectomy in patients where the cancer was converted from an unresectable to resectable state by chemotherapy, would be better compared with those of chemotherapy alone for unresectable colorectal cancer (clinical question 14) [27-29].

The limitation of this set of guidelines is that our extensive literature review only supports hepatectomy strongly for liver metastases from colorectal cancer and GEP-NETs. In this set of guidelines, clinical questions were selected from the topics that still remain controversial, and a systematic literature search and analysis revealed that in the other clinical questions, robust, useful, evidenced-based recommendations cannot be provided because of insufficient reported literature. When additional research is published, the status of recommendations for these unsolved clinical questions will be updated in future revisions of these current guidelines.

Clinical Question 1.

Is magnetic resonance imaging (MRI) recommended for the diagnosis and planning of appropriate treatment of liver metastases?

Recommendation

When operative resection is planned for patients with liver metastases, the addition of preoperative MRI to computed tomography (CT) is recommended, but with only a weak level of confidence.

(Grade of recommendation: weak; quality of evidence: moderate)

Currently, CT and ultrasonography are commonly used for the diagnosis of liver metastases and for patient follow-up after treatment because of their wide availability and convenience. MRI (either gadolinium-ethoxybenzyl-diethylenetriamine pentaacetic acid-enhanced MRI [EOB-MRI] or diffusion-weighted MRI [DW-MRI]) is more sensitive than CT for the detection of liver metastases [30,31], but it is still unclear whether MRI should be recommended for the diagnosis of liver metastases.

From our systematic review of the literature, one RCT, nine cohort or case control studies, and two meta-analyses were accepted for this guideline. These studies reported the sensitivity and specificity of EOB-MRI for the diagnosis of liver metastases as 63%-100% and 42%-100%, respectively, whereas studies using CT gave sensitivities and specificities of 61%–91% and 42%–100%, respectively. Our meta-analysis of those reports (Fig. 2 and 3) revealed that the diagnostic value of EOB-MRI is superior to that of CT [30-48]. One RCT also reported that EOB-MRI is superior to CT as a modality for operative planning because 47.1% of the planned operative procedures based on the preoperative CT evaluation of liver metastases were modified during the operation, whereas only 27.7% of the planned

procedures were modified when EOB-MRI was used as the preoperative evaluation [49]. It should be noted that MRI cannot screen for metastases throughout the rest of the body and that MRI is available only in limited facilities. There are no reports in which MRI is suggested to be a useful modality for patient follow-up.

Regarding DW-MRI, an RCT demonstrated that DW-MRI is superior to CT in terms of diagnosis of liver metastases [50]. Therefore, when contrast material cannot be used for some reason, such as allergy, DW-MRI can be a useful substitution for EOB-MRI for the diagnosis of liver metastases when operative resection is planned.

In terms of the cost-effectiveness, EOB-MRI has a cost benefit for the evaluation of the resectability of liver metastases due to a lesser need for additional images and an overall similar cost compared to contrast-enhanced CT (CE-CT) or other CE-MRI techniques in some European and Asian countries [51,52].

Clinical Question 2.

Is MRI recommended for diagnosis of liver metastases that disappear after neoadjuvant therapy?

Recommendation

MRI is recommended for diagnosis of liver metastases that disappear after neoadjuvant therapy, but with only a weak level of confidence.

(Grade of recommendation: weak; quality of evidence: low)

Even if liver metastases seem to “disappear” on imaging after neoadjuvant therapy (so-called “disappearing liver metastases”), this does not mean that a complete pathologic response of the liver metastases has been attained. The different MRI techniques (EOB-MRI and DW-MRI) are more sensitive than CT for the detection of liver metastases [30,31], but it is still unclear whether EOB-MRI is clinically useful or cost-effective and should be recommended for the diagnosis of liver metastases that disappear after neoadjuvant therapy.

From our systematic review of the literature, 8 cohort/case-control studies and 2 meta-analyses were accepted for this guideline. Chemotherapy can cause fatty changes in the liver or sinusoid injury, and it decreases the sensitivity of both CT and MRI for detecting liver metastases; however, MRI has been reported to be superior to CT in diagnostic accuracy [48]. According to the literature, the positive predictive values of EOB-MRI and CT in the diagnosis of liver metastases that disappear after neoadjuvant therapy are 78%–85% and 35%–41%, respectively [53,54]. The recurrence rate of liver metastases that disappear after chemotherapy as defined by EOB-MRI was reported to be 6%–11% [53–55], whereas the recurrence rate for those defined by CT was 31%–33% [53,54].

Given these findings, EOB-MRI appears to be superior to CT in the diagnosis of “true” disappearance (i.e., complete pathologic resolution) of liver metastases; however, reports showing the usefulness of MRI for the diagnosis of liver metastases that disappear after neoadjuvant therapy are currently only based on the small cohort studies.

In terms of the cost-effectiveness, two studies have reported that EOB-MRI was superior to CT because no additional imaging examinations were needed, and changes in the operative procedure due to new lesions found during the operation were less frequent than with CT [51,52].

In CQ1 and 2, the majority of studies investigated colorectal liver metastases. Therefore, it is still unclear whether this recommendation can be applicable to the diagnosis of liver metastases from not only colorectal cancer but other malignancies. However, in the hepatobiliary phase of EOB-MRI, it has

Accepted Article

been reported that up to half of the administered dose progressively accumulates in hepatocytes; and therefore, metastatic tumors which do not include hepatocyte are well recognized. Thus, theoretically, this recommendation could be applicable to liver metastases from all types of malignancies, but further investigation will be needed in the future.

Clinical Question 3.

Is a parenchymal-sparing hepatectomy more effective than a major hepatectomy for patients with liver metastases?

Recommendation

Parenchymal-sparing hepatectomy is recommended over major hepatectomy for patients with colorectal liver metastases, but with only a weak level of confidence.

(Grade of recommendation: weak; quality of evidence: low)

Hepatectomy is an effective treatment for the multidisciplinary treatment of colorectal liver metastases (CRLMs). In recent years, parenchymal-sparing hepatectomy (PSH) has often been performed to maximize the residual liver capacity and thereby avoid the risk of postoperative liver failure [56-62]. PSH is more useful than major hepatectomy (MH) from the viewpoint of preserving residual liver capacity, but the resection distance from the tumor is usually less, so many investigators worry that local recurrences will increase and the prognosis will worsen. Therefore, for this clinical question, we performed a systematic review of PSH and MH and performed a meta-analysis concerning prognosis and complications.

Our literature search identified no RCTs comparing PSH and MH. Since 2000, seven cohort studies have been published comparing PSH with MH [56-62]. All of these cohort studies focused on CRLMs. Although each of the accepted papers included almost more than 100 patients, the evidence level for evaluating the superiority of PSH to MH was low (C). A meta-analysis showed no differences in 5-year overall survival (OS) rate and 3-year recurrence-free survival (RFS) rate; in contrast, the complication rate (Clavien-Dindo ≥ 3) was significantly less for PSH than for MH (Fig. 4). There was no study comparing PSH and MH for liver metastases other than CRLMs.

Both PSH and MH are commonly performed types of hepatectomy and can be readily clinically adapted for CRLMs. The decreased rate of postoperative complications associated with PSH is a great benefit for the patient. In contrast, the potential disadvantage of PSH might be in postoperative local recurrence caused by a positivity of the surgical margin. Neither surgical margin positivity nor RFS rate differed statistically between PSH and MH in most reports. Nevertheless, because the current level of evidence remains poor, which procedure should be adopted depends on the values of the patient or the surgeon's experience.

Clinical Question 4.

Is laparoscopic liver resection more effective than open liver resection for patients with liver metastases?

Recommendation

Laparoscopic liver resection is recommended over open liver resection for patients with colorectal liver metastases, but with only a weak level of confidence.

(Grade of recommendation: weak; quality of evidence: moderate)

Two RCTs compared laparoscopic liver resection (LLR) with open liver resection (OLR) for CRLMs [63,64]. Note that most of the operative procedures in these RCTs were minor hepatectomies (Table 1); therefore, reliable evidence for MH is lacking. In short-term outcomes, postoperative morbidity and postoperative hospital stay were statistically significantly less after LLR than after OLR, whereas operative time, intraoperative blood loss, rate of blood transfusion, and mortality were equal between the two groups. Furthermore, the health-related quality of life assessed by the Short Form 36

questionnaire was better in the LLR group for up to 4 months postoperatively [65]; importantly, there were no differences regarding OS and disease-free survival (DFS) [64].

In addition to the RCTs, numerous non-RCT studies have been performed. However, many contained potential biases in terms of selection for tumor size, number of metastases, and location of the CRLMs. Therefore, we conducted a meta-analysis limited to 11 studies using some form of propensity score matching (PSM) [66-76] with well-balanced patient characteristics regarding operative time, intraoperative blood loss, rates of blood transfusion, morbidity (Clavien-Dindo classification ≥ 3), mortality, postoperative hospital stay, R0 resection rate, 5-year OS, and 5-year DFS. Operative time was statistically significantly greater with LLR than with OLR, whereas intraoperative blood loss, morbidity rate, and postoperative hospital stay were significantly less with LLR (Fig. 5). The mortality rate tended to be better after LLR, and the R0 resection rate tended to be greater after OLR. In contrast, the blood transfusion rate was identical in the two groups. With regard to long-term results, there were no significant differences in the 3- or 5-year OS and DFS between the groups. Of note, patients undergoing LLR in these PSM studies were well-selected patients. Therefore, clinicians should only recommend LLR for patients matching the selection criteria. Also, the location of the tumor should be considered when determining whether LLR is indicated because of the characteristics of the liver anatomy and technical difficulty during LLR of tumors in certain locations. The indications for LLR are well-described in the inclusion and exclusion criteria of the 2 RCTs (Table 1). Recently, a unique patient-level meta-analysis of RCTs and PSM studies was published and demonstrated a long-term survival benefit of LLR over OLR [77].

There was one study of LLR for liver metastases from gastric cancer [78], but no studies for other kinds of extrahepatic cancers. The basic considerations for LLR for the other liver metastases should be similar to those for CRLMs, but further investigation is necessary to clarify the efficacy of LLR for other cancers.

Clinical Question 5.

Is local ablation therapy recommended over hepatic resection for patients with liver metastases?

Recommendation

Local ablation therapy is not more highly recommended than hepatic resection for patients with colorectal liver metastases, but with only a weak level of confidence.

(Grade of recommendation: weak; quality of evidence: low)

ABT has become a safe and minimally invasive therapy for local control of primary liver malignancies.

Although ABT is performed frequently worldwide in patients with liver metastases from extrahepatic neoplasms, it is unclear whether ABT is as effective as hepatic resection (HR) for patients with liver metastases. To create guidelines, meta-analyses comparing HR and ABT were performed for 3 categories: 1) multiple metastases; 2) single isolated metastases, and 3) single metastases with ≤ 3 cm diameter; and a meta-analysis comparing HR and HR in combination with ABT (HRABT) was performed. No prospective studies comparing HR with ABT were identified. Outcomes of the studies in the meta-analysis included OS, DFS, local recurrence rate, hepatic recurrence rate, and rate of all complications. These meta-analyses were performed and limited to patients with CRLM treated with HR and/or ABT.

For multiple CRLMs, the 5-year OS, 3-year DFS, and local recurrence rate were statistically significantly better after HR than after ABT (Fig. 6a–c) [79-91]. Overall complication rates were comparable in the two groups. For a single CRLM, 5-year OS and local recurrence rates after HR were statistically significantly better than after ABT, whereas 3-year DFS and overall complication rates were

comparable in the two groups. Similarly, for all single metastases and those with ≤ 3 cm diameter, there were no differences in 5-year OS and 3-year DFS between HR and ABT; however, the local recurrence rate was statistically significantly greater after ABT than after HR. Two studies that reviewed single CRLMs of ≤ 2 cm diameter showed that local recurrence rates after ABT were not different than after HR [86,91]. Comparing HR and HRABT for multiple liver metastases, the 3-year OS was statistically significantly greater after HR than after HRABT (Fig. 6d) [80, 83, 87,90,92-98], but there were no differences in the 3-year DFS and overall complication rate.

For patients with unresectable CRLM, a prospective randomized study comparing chemotherapy alone with chemotherapy plus ABT demonstrated better progression-free survival [99] and OS [100] in the chemotherapy-plus-ABT group than in the chemotherapy-alone group.

For non-CRLMs, there was a comparative cohort study of patients with liver metastases from gastric cancer and a meta-analysis of retrospective cohort studies of patients with liver metastases from breast cancer [101,102]. In the gastric cancer study, OS and DFS after HR was statistically significantly better than after ABT [101]. In the breast cancer study, HR was better than ABT for the 3-year DFS and OS [102]. Currently, there are no comparison studies that show ABT is better than HR for patients with non-CRLM.

HR is the treatment of choice for single CRLMs of ≤ 3 cm diameter. To clarify the evidence and the usefulness of ABT for patients with liver metastases, it will be necessary to carry out an RCT [103], or at least to do a study with evidence-based PSM with detailed consideration of multiple factors such as size, number, and location of liver metastases; liver function; patient condition (age, comorbidities, and activities of daily living); timing of treatment; and chemotherapeutic effect. Additionally, it is necessary to consider the new microwave ablation system [104] for metastatic liver tumors.

Clinical Question 6.

Is hepatectomy recommended for patients with liver metastases from gastric cancer?

Recommendation

Hepatectomy is not recommended for patients with liver metastases from gastric cancer, but with only a weak level of confidence.

(Grade of recommendation: weak; quality of evidence: low)

The prognosis of patients with gastric cancer–related liver metastases (GCLM) is quite poor due to the coexistence of non-curable clinical factors, such as peritoneal dissemination or distant lymph node metastases. Although chemotherapy is generally considered the treatment of choice, hepatectomy for selected patients with GCLMs of a small number (<3) or size (<5 cm) has been reported to lead to long-term survival in some patients [15, 16]. The aim of this clinical question was to investigate whether hepatectomy with adjuvant chemotherapy or chemotherapy alone should be recommended for GCLM.

Although there was no study using PSM to compare hepatectomy with adjuvant chemotherapy to chemotherapy alone for patients with GCLM, several studies reported the efficacy of adjuvant chemotherapy after hepatectomy with regimens such as docetaxel/cisplatin/5-fluorouracil or epirubicin/cisplatin/5-fluorouracil [105,106]. Case series have also reported that adjuvant chemotherapy may provide benefit for GCLM [107-109]. In contrast, systematic reviews of 17 studies [110] and 19 studies [111] showed that hepatectomy appears to provide a survival benefit for patients with a solitary metastasis, unilobar metastases, and metachronous presentation. Shirasu et al. [108] showed that unilobar liver metastases treated with hepatectomy was the only independent favorable prognostic factor. Tiberio et al. [112] also reported that aggressive, multimodal management combining

radical operation with adjuvant chemotherapy offers the best results and the possibility of long-term survival in selected patients undergoing synchronous resection of liver metastases along with resection of the primary gastric cancer.

Several prognostic factors associated with better survival were identified, such as a solitary metastasis, unilobar metastases, size of the GCLMs ≤ 3 or ≤ 5 cm, metachronous metastases, and a more favorable pathology of cellular differentiation of the primary cancer [15, 16, 24, 25, 105, 109, 110, 112-125]. Although selection bias in each study should be considered when interpreting outcomes, 5-year OS after hepatectomy for GCLM was 9-43% [15, 16, 24, 25, 105, 106, 113, 115-125].

Postoperative complications, such as intra-abdominal abscess and bile leakage, were almost the same as those in other studies of hepatectomy [105].

Although the above review contained only retrospective studies with small sample sizes, radical resection of GCLM might lead to greater survival in selected patients. The inherent selection bias of each article should be strongly considered. When interpreting the prognosis of patients with GCLM, survival will be poor if there are coexisting non-curable clinical factors, such as peritoneal dissemination or lymph node metastases. Therefore, hepatectomy with adjuvant chemotherapy for patients with GCLM cannot be recommended compared with chemotherapy alone other than for a limited number of appropriately selected patients.

Clinical Question 7.

Is hepatectomy recommended for patients with liver metastases from gastrointestinal stromal tumors (GIST)?

Recommendation

Hepatectomy with adjuvant imatinib therapy is recommended for patients with liver

metastases from GIST, but with only a weak level of confidence.

(Grade of recommendation: weak; quality of evidence: low)

Operative resection combined with tyrosine kinase inhibitors (TKIs) including imatinib is standard therapy for GIST. Liver metastases mainly occur either as metastatic disease at the time of diagnosis or as recurrent disease after prior resection of the primary site. Before imatinib therapy was available, the hepatic recurrence rate after resection of liver metastases was as great as 80%–90%. Currently, however, imatinib therapy is available and may be administered in conjunction with HR.

No large RCT has yet been conducted to compare the therapeutic results of hepatectomy with those of treatment with TKIs alone. According to a small RCT, hepatectomy with preoperative (neoadjuvant) and postoperative (adjuvant) imatinib therapy was associated with significantly greater OS than imatinib therapy alone [13]. Additionally, a multicenter, retrospective study showed that hepatectomy with concomitant TKI therapy resulted in longer median OS (89 months) than TKI therapy alone (53 months) [14].

Most studies have shown that therapeutic results for patients with GIST liver metastases improved when hepatectomy is combined with a TKI. According to recent reports, the 5-year survival rate of these patients is 50%–91% [126–129], with a median OS of 41.8 months [130]. The occurrence of postoperative complications was found to be 0%–50% [13, 126, 128, 129, 131–134], and only a few mortalities were reported [133, 134].

Although hepatectomy was reported to be performed 6–12 months after imatinib therapy was given as neoadjuvant treatment [13, 134–136], little evidence is available to clarify the optimal timing of hepatectomy after imatinib therapy. In one study, imatinib resistance occurred in approximately 50% of patients after 18 months of neoadjuvant imatinib therapy [137].

Regarding adjuvant imatinib therapy, it has been recommended that a 3-year postoperative course

of adjuvant therapy with imatinib after complete resection for high-risk GISTs is appropriate [138]. The optimal duration for imatinib therapy after hepatectomy, however, has also not been determined.

Switching to sunitinib therapy has been recommended in patients with imatinib resistance.

However, metastatic lesions could be completely resected after sunitinib therapy in only 50% of patients, and in addition, the morbidity rate was as great as 54%, including a re-operation rate of 16%, and the DFS was reported to be as short as 5.8 months [139]. Based on these results from a single report, resection of GIST-related liver metastases after sunitinib therapy administered following the development of imatinib resistance is not included in this recommendation.

Thus, hepatectomy with neoadjuvant and/or postoperative adjuvant imatinib therapy for resectable GIST liver metastases is recommended, but with only a weak level of confidence.

Clinical Question 8.

Is hepatectomy recommended for patients with liver metastases from biliary tract cancer?

Recommendation

Hepatectomy is not recommended for patients with liver metastases from biliary tract cancer, but with only a weak level of confidence.

(Grade of recommendation: weak; quality of evidence: low)

Small case series and observational studies regarding treatment strategies for liver metastases from biliary tract cancers have been published. Sano et al. reported a series of 139 cases of hepatectomy for liver metastases from biliary tract cancer with a 5-year survival of 17% after the hepatectomy [3]. In an observational study, 5-year survival rates were 45% for 13 cases of hepatectomy for metachronous

liver metastases from biliary tract cancer and 0% for 9 cases of unresectable liver metastases [17]. Motoyama et al. also reported 5-year OS rates of 40% after hepatectomy in 15 patients and 7% in 16 patients who had chemotherapy alone and concluded that hepatectomy can improve the prognosis in selected patients [18]. All these are retrospective, case-observation studies, and a strong selection bias is likely involved; nevertheless, hepatectomy might be effective treatment for highly selected patients with metachronous liver metastases from biliary tract cancer who fulfill certain strict criteria. Although it is difficult to provide definitive evidence about who is eligible for resection, Sano et al. reported that 3 or fewer metastases of <3 cm diameter each and a potentially R0/1 resection are independent prognostic factors for a better outcome [3]. Others have reported that patients with solitary liver metastases [18] and those in whom the metachronous liver recurrence occurred more than 2 years after resection of the biliary primary have a better prognosis [140]. There is still no evidence regarding the benefit of liver resection for synchronous liver metastases from biliary tract cancer. In the studies above, the indications for hepatectomy for liver metastases from biliary tract cancer should be strict, involving not only non-synchronous hepatic metastases which can be removed with an R0/1 resection but also those with certain other conditions, such as 3 or fewer metachronous tumors smaller than 3 cm developing >2 years after the resection of the primary site. Therefore, in the absence of definitive evidence, hepatectomy for liver metastases from biliary tract cancer is not recommended except when the patient fulfills the strict criteria outlined above, but this recommendations is given with only a weak level of confidence.

Clinical Question 9.

Is hepatectomy recommended for patients with liver metastases from ovarian cancer?

Recommendation

Hepatectomy is recommended for patients with liver metastases from ovarian cancer including peritoneal dissemination invading the liver, but with only a weak level of confidence.

(Grade of recommendation: weak; quality of evidence: low)

Complete resection is the best treatment to prolong survival for advanced ovarian cancer, and primary debulking followed by chemotherapy is currently regarded as the standard strategy. Several studies support a survival advantage in patients who undergo optimal debulking (<1 cm residual disease) compared to suboptimal debulking (≥ 1 cm residual disease) [141-144]. Hepatectomy is needed for patients with liver metastases or peritoneal dissemination invading into the liver from ovarian cancer.

Currently, however, there are no criteria concerning whether liver resection should be performed.

Although we could not identify any RCTs, 4 retrospective cohort studies and 7 case series were identified. A meta-analysis of OS was not possible because the operative outcomes were analyzed differently in the studies. The reported 5-year survival rates were 39%–50% [7, 8, 145, 146]. Roh et al. [7] reported that debulking with hepatectomy improved OS in patients with ovarian cancer with liver metastases. Although optimal debulking improved OS in patients with liver metastases or peritoneal dissemination invading into the liver from ovarian cancer [147], oncologic outcomes improved in patients in whom a complete resection of the liver lesions (R0) can be achieved [9, 148, 149].

Prognosis after hepatectomy for liver involvement via peritoneal dissemination was better than for hematogenous liver metastases [150]. The morbidity rates of debulking involving a hepatectomy were 0%–20%, but these data included complications of the concomitant resection of the primary site and peritoneal metastases performed at the time of the hepatectomy. Because mortality associated with

hepatectomy was also reported [151], it is necessary to evaluate preoperative liver function and residual liver volume after resection for estimating the safety of hepatectomy.

Based on these results, hepatectomy with chemotherapy for patients with liver metastases or peritoneal dissemination invading into the liver from ovarian cancer is recommended over chemotherapy alone, but with a weak level of confidence. Regarding hematogenous hepatic metastasis, hepatectomy should be done only selectively, after considering the invasiveness of hepatectomy and the need for complete resection.

Clinical Question 10:

Is hepatectomy recommended for patients with liver metastases from pancreatic cancer?

Recommendation:

Hepatectomy is recommended against for patients with liver metastases from pancreatic cancer, but with only a weak level of confidence.

(Grade of recommendation: weak; quality of evidence: low)

In general, liver metastases in patients with pancreatic cancer represent an incurable disease, and mean survival is less than 1 year. There have been several anecdotal series and some retrospective case series that reported relatively favorable prognoses with OS of 20–26 months when hepatectomy was performed, but all the reports have involved highly selected patients, such as those with isolated metastases and no evidence of other sites of disease [3, 152]. No prospective study has compared hepatectomy for liver metastases from pancreatic cancer with non-operative treatment. In previous

retrospective studies of simultaneous resection of the primary pancreatic cancer and synchronous liver metastases, median survival was from 5.9 to 14.5 months; and the 5-year survival rates were from 0% and 7% (Table 2) [153-159]. For patients with synchronous liver metastases from pancreatic cancer, Tachezy and colleagues conducted a multicenter, retrospective, comparative study evaluating operative resection of the primary pancreatic cancer and the liver metastases with a “matched” cohort who underwent biliary and duodenal bypass only, and showed better OS in the resection group (14.5 vs 7.5 months; $P < 0.001$) [158]. This report, however, is subject to considerable bias in terms of patient selection related to the methodology of matching. OS after resection of metachronous metastases was reported as ranging from 7 to 26 months [3, 152, 160-162], but the evidence to support operative resection for metachronous liver metastases is poor due to the heterogeneity of each report and the very real suspicion of patient selection. In contrast, in recent years, there have been some reports of so-called “conversion surgery”, which is defined as operative resection for patients who achieved good therapeutic outcomes with effective neoadjuvant chemotherapy with or without radiation therapy for initially unresectable pancreatic cancer, even with liver metastases [163,164]. Although the results of conversion surgery are encouraging, its clinical value is as yet unproven as no formal studies comparing comparable groups are available; therefore, this topic requires additional investigation. In conclusion, there is no reliable evidence to support hepatectomy for liver metastases of pancreatic cancer.

Clinical Question 11.

Is hepatectomy recommended for patients with liver metastases from breast cancer?

Recommendation

We recommend against hepatectomy for patients with liver metastases from breast cancer, but with only a weak level of confidence.

(Grade of recommendation: weak; quality of evidence: low)

Treatment for breast cancer with distant metastasis is generally palliative, and usually systemic treatment is selected. Most liver metastases from breast cancer do not occur as isolated metastases; they are usually associated with systemic disease at other sites, such as lung or bone. Therefore, liver resection is rarely performed for liver metastases from breast cancer. Despite this, several reports have suggested a more favorable prognosis after hepatectomy.

Although we could not identify any RCTs, 4 observational cohort studies [165-168] and 12 case series were identified. OS could be analyzed in 3 of the cohort studies. Our meta-analysis of these 3 cohorts revealed that hepatectomy did not improve 5-year OS (Fig. 7), even though hepatectomy in these studies was performed in highly selected patients in which an R0 resection was achieved, there were no extrahepatic metastases, the liver metastases become obvious years after the resection of the primary breast cancer, and concomitant effective systemic antitumor therapies (chemotherapy, hormonal therapy, and targeted therapy) were used.

Four cohorts and 6 case series that reported complications of the hepatectomy were identified. The complication rates were reported to be 10%–23% [165-174].

These results indicate that liver metastases from breast cancer are rarely isolated to the liver, and hepatectomy cannot be recommended when compared to chemotherapy alone, except possibly in highly selected patients with confirmed isolated liver metastases. The invasiveness of the hepatectomy and the possibility of curative resection should be considered when selecting hepatectomy.

Hepatectomy, however, may be justified in strictly selected patients who have very favorable prognostic circumstances and in whom the risk of the procedure is low.

Clinical Question 12.

Is hepatectomy recommended for patients with liver metastases from gastroenteropancreatic neuroendocrine tumors (GEP-NETs)?

Recommendation

Hepatectomy with curative intent is strongly recommended for patients with liver metastases from G1/G2 GEP-NET compared with non-resectional treatment.

(Grade of recommendation: strong; quality of evidence: low)

The long-term prognosis of patients with G1/G2 GEP-NET liver metastases without extrahepatic metastases is consistently reported to be improved by hepatectomy with curative intent [10-12, 175-186]. A systematic review and meta-analysis were performed to evaluate the effectiveness of hepatectomy for liver metastases from GEP-NET.

No RCTs were identified from the systematic reviews. In the previous reports of hepatectomy for liver metastases from GEP-NET, the 5- and 10-year OS rates reached 71% (31%–100%) and 42% (0%–100%), respectively [10-12, 175-186]. In contrast to these encouraging results, the 3-, 5-, and 10-year rates of RFS were 32% (24%–69%), 29% (6%–66%), and 1% (0–11%), respectively [10-12, 175-186]. Although hepatectomy for liver metastases from GEP-NET has consistently been reported to be effective, the evidence level was low due to small patient numbers and probable bias in patient selection. We accepted 11 cohort studies for a meta-analysis comparing outcomes between those receiving hepatectomy and those treated without hepatectomy; we evaluated the rates of 5-year OS,

relief of symptoms, and postoperative complications [175-185]. The inclusion criteria for hepatectomy in each study were not thoroughly reported, and some questions remain as to whether the stage of disease was similar in the hepatectomy and non-hepatectomy groups. Although this meta-analysis included patients who underwent what was an R2 resection involving debulking combined with ABT, most of patients underwent hepatectomy with curative intent. The rate of 5-year OS was consistently better in the hepatectomy group (74.7% vs 34.3%, $P < 0.00001$) (Fig. 8a). Relief of symptoms, including those related to hormone secretion as well as mechanical symptoms, such as pain or obstruction, was also better in the hepatectomy group (93.4% vs 75%, $P = 0.02$) (Fig. 8b), and the rate of post-treatment complications did not differ between the 2 groups ($P = 0.45$) (Fig. 8c). Although the evidence level is low, hepatectomy for G1/G2 GEP-NET liver metastases with curative intent is strongly recommended compared to non-resectional treatment, because the majority of the reports demonstrated its usefulness.

Debulking for unresectable liver metastases from GEP-NET reportedly improved not only the long-term prognoses in patients with non-functional liver metastases from GEP-NET but also provided substantial relief of symptoms refractory to non-operative treatment; similar outcomes were present in patients with functional GEP-NET [10-12,186]. The appropriate criteria for patient selection for debulking for GEP-NET liver metastases are not yet well-described nor accepted universally. Therefore, a recommendation for debulking procedures cannot be made at this time because of insufficient evidence.

NET G3, which was newly defined in the 2019 revision of the WHO classification (Digestive System Tumours), was not included in this study, and neuroendocrine carcinoma was also excluded from this study because tumor characteristics differed significantly when compared to the more frequent G1/G2 GEP-NETs.

Clinical Question 13.

Is systemic therapy after hepatectomy recommended for patients with liver metastases from any extrahepatic cancer?

Recommendation

Systemic therapy after hepatectomy is recommended for patients with colorectal liver metastases, but with only a weak level of confidence.

(Grade of recommendation: weak; quality of evidence: high)

Systemic therapy after hepatectomy is recommended for patients with liver metastases from gastric cancer, but with only a weak level of confidence.

(Grade of recommendation: weak; quality of evidence: very low)

For patients with resectable liver metastases, the treatment method that is most expected to decrease mortality is operative resection. In general, however, the recurrence rate after resection is high.

Therefore, whether chemotherapy after resection of liver metastases decreases the recurrence rate and mortality is an important clinical issue.

This clinical question studied colorectal cancer, gastric cancer, pancreatic cancer, biliary tract cancer, and GEP-NET. We excluded GIST, breast, and ovarian cancers and GEP-NET because the type of chemotherapy is different from that for other cancers. Because few reports in pancreatic and biliary tract cancer and GEP-NET were identified, recommendations were made only for colorectal

cancer and gastric cancer in this clinical question.

For colorectal cancer, 2 RCTs, the FFCD09002 trial [19], a trial of oral uracil-tegafur with leucovorin by Hasegawa et al. [20], and 1 pooled analysis of fluorouracil plus folinic [21] acid have been reported. We performed a meta-analysis of 5-year survival rate in the 3 above-mentioned, randomized, phase III trials [20,21] regarding the 5-year survival rate (Fig. 9a). Consistent with a recent retrospective study adopting PSM [187], the results suggested that administering chemotherapy after hepatectomy increased the 5-year survival rate by 10% (95% CI: 9%–28%, $P = 0.32$) compared with hepatectomy alone. The relative risk of overall survival was 0.80 (95% CI: 0.56–1.16, $P = 0.24$). The progression-free, disease-free, and recurrence-free survival rates were also better in the postoperative chemotherapy group in each controlled study. Furthermore, chemotherapy using fluorouracil-based regimens is generally well-tolerated. Based on these data, we weakly recommend including adjuvant chemotherapy after resection of liver metastases from colorectal cancer.

For gastric cancer, however, there has been no RCT of adjuvant chemotherapy after resection of liver metastases. Retrospective cohort studies involving patients from single institutions and several multi-institutional studies have reported univariate analyses of patients who did or did not undergo postoperative chemotherapy after hepatectomy for gastric cancer liver metastases. Using data from 5 of the reports, we performed a meta-analysis of the 5-year survival rate (Fig. 9b) [22-26]. The results suggested that administering chemotherapy after hepatectomy did not significantly increase the 5-year survival rate compared with hepatectomy alone (improvement of 6%; 95% CI: 8–19%, $P = 0.42$). The relative risk was 0.98 (95% CI: 0.84–1.14, $P = 0.82$).

Combining the above evidence, the consideration about the possibility of cure, and the global standard for advanced disease, we weakly recommend performing chemotherapy after hepatectomy for liver metastases from gastric cancer, but with only a weak level of confidence because there is no good evidence of effectiveness.

Clinical Question 14.

Is conversion surgery recommended for patients with initially unresectable liver metastases from any extrahepatic cancer that become resectable after effective systemic therapy?

Recommendation

Conversion surgery is recommended for patients with colorectal liver metastases, but with only a weak level of confidence.

(Grade of recommendation: weak; quality of evidence: very low)

Conversion surgery is defined as surgical resection of hepatic metastases that were evaluated initially as being unresectable but become resectable after chemotherapy. Its usefulness was examined in eight cancer types, including colorectal cancer, gastric cancer, GIST, biliary tract cancer, pancreatic cancer, breast cancer, ovarian cancer, and GEP-NET.

Although we could not identify any RCTs or retrospective cohort studies for colorectal cancer, case series were identified, including cases of extrahepatic metastasectomy, for patients with colorectal cancer. The reported 3-year and 5-year survival rates were 40%-80% and 30%-76%, respectively; these figures are promising when compared with the 5-year survival rate of 18.8% in patients with stage IV colorectal cancer [25,28,29,188-199]. Based on the large treatment effect, conversion surgery after systemic neoadjuvant chemotherapy in patients with liver metastases from colorectal cancer that were judged initially as unresectable can be weakly recommended, but with only low quality of evidence.

Although there have been several anecdotal reports of patients with a response to chemotherapy

who underwent hepatectomy for liver metastases from other extrahepatic primary cancers and achieved greater survival compared with chemotherapy alone [200,201], there are no RCTs, retrospective cohort studies, or case series to examine the benefit of conversion surgery. Therefore, at the present time, we cannot recommend conversion surgery for patients with gastric, biliary tract, pancreatic, breast, or ovarian cancer, nor for those with GIST or GEP-NET.

References

- 1) Van Cutsem E, Cervantes A, Adam R, Sobrero A, Van Krieken JH, Aderka D, et al. ESMO consensus guidelines for the management of patients with metastatic colorectal cancer. *Ann Oncol*. 2016; 27:1386-422.
- 2) Pavel M, O'Toole D, Costa F, Capdevila J, Gross D, Kianmanesh R, et al. ENETS consensus guidelines update for the management of distant metastatic disease of intestinal, pancreatic, bronchial neuroendocrine neoplasms (NEN) and NEN of unknown primary site. *Neuroendocrinology*. 2016; 103:172-85
- 3) Sano K, Yamamoto M, Mimura T, Endo I, Nakamori S, Konishi M, et al. Japanese Society of Hepato-Biliary-Pancreatic Surgery. Outcomes of 1,639 hepatectomies for non-colorectal non-neuroendocrine liver metastases: a multicenter analysis. *J Hepatobiliary Pancreat Sci*. 2018; 25:465-475
- 4) Guyatt GH, Oxman AD, Vist GE, Kunz R, Falck-Ytter Y, Alonso-Coello P, et al; GRADE Working Group: GRADE: an emerging consensus on rating quality of evidence and strength of recommendations. *BMJ*. 2008; 336:924–6.
- 5) Andrews J, Guyatt G, Oxman AD, Alderson P, Dahm P, Falck-Ytter Y, et al. GRADE guidelines: 14. Going from evidence to recommendations: the significance and presentation of recommendations.

J Clin Epidemiol. 2013; 66: 719-25.

- 6) Andrews JC, Schunemann JC, Oxman AD, Pottie K, Meerpohl JJ, Coello PA, et al. GRADE guidelines: 15. Going from evidence to recommendation-determinants of a recommendation's direction and strength. J Clin Epidemiol. 2013; 66: 726-35.
- 7) Roh HJ, Kim DY, Joo WD, Yoo HJ, Kim JH, Kim YM, et al. Kim YT, Nam JH. Hepatic resection as part of secondary cytoreductive surgery for recurrent ovarian cancer involving the liver. Arch Gynecol Obstet 2011; 284:1223-9.
- 8) Lim MC, Kang S, Lee KS, Han SS, Park SJ, Seo SS, et al. The clinical significance of hepatic parenchymal metastasis in patients with primary epithelial ovarian cancer.
- 9) Rodriguez N, Miller A, Richard SD, Rungruang B, Hamilton CA, Bookman MA, et al. Upper abdominal procedures in advanced stage ovarian or primary peritoneal carcinoma patients with minimal or no gross residual disease: an analysis of Gynecologic Oncology Group (GOG) 182. Gynecol Oncol 2013; 130:487-492.
- 10) Frilling A, Clift AK. Therapeutic strategies for neuroendocrine liver metastases. Cancer. 2015; 121:1172-86.
- 11) Pavel M, Baudin E, Couvelard A, Krenning E, Öberg K, Steinmüller T, et al. Barcelona Consensus Conference participants. ENETS Consensus Guidelines for the management of patients with liver and other distant metastases from neuroendocrine neoplasms of foregut, midgut, hindgut, and unknown primary. Neuroendocrinology. 2012; 95:157-76.
- 12) Tsimimigras DI, Squires MH, Cloyd JM, Pawlik TM. Treatment strategies for neuroendocrine liver metastases: an update. Expert Opin Orphan Drugs. 2019; 7:327-335.
- 13) Xia L, Zhang MM, Ji L, Li X, Wu XT. Resection combined with imatinib therapy for liver metastases of gastrointestinal stromal tumors. Surg Today 2010; 40:936-942.
- 14) Shi YN, Li Y, Wang LP, Wang ZH, Liang XB, Liang H, et al. Gastrointestinal stromal tumor (GIST)

with liver metastases: An 18-year experience from the GIST cooperation group in north china. *Medicine (Baltimore)* 2017; 96: e8240.

- 15) Kinoshita T, Kinoshita T, Saiura A, Esaki M, Sakamoto H, Yamanaka T. Multicentre analysis of long-term outcome after surgical resection for gastric cancer liver metastases. *Br J Surg.* 2015; 102:102-7.
- 16) Oki E, Tokunaga S, Emi Y, Kusumoto T, Yamamoto M, Fukuzawa K, et al. Surgical treatment of liver metastasis of gastric cancer: a retrospective multicenter cohort study (KSCC1302). *Gastric cancer.* 2016; 19:968-76.
- 17) Kurosaki I, Minagawa M, Kitami C, Takano K, Hatakeyama K. Hepatic resection for liver metastases from carcinomas of the distal bile duct and of the papilla of Vater. *Langenbecks Arch Surg* 2011; 396:607-13.
- 18) Motoyama H, Kobayashi A, Yokoyama T, Shimizu A, Kitagawa N, Notake T, et al. Survival Benefits of Surgical Resection in Patients with Recurrent Biliary Tract Carcinoma. *World J Surg* 2017; 41:2817-29.
- 19) Portier G, Elias D, Bouche O, Rougier P, Bosset JF, Saric J, et al. Multicenter randomized trial of adjuvant fluorouracil and folinic acid compared with surgery alone after resection of colorectal liver metastases: FFCD ACHBTH AURC 9002 trial. *J Clin Oncol* 2006; 24:4976-4982.
- 20) Hasegawa K, Saiura A, Takayama T, Miyagawa S, Yamamoto J, Ijichi M, et al. Adjuvant oral uracil-tegafur with leucovorin for colorectal cancer liver metastases: A randomized controlled trial. *PloS one* 2016;11: e0162400.
- 21) Mitry E, Fields AL, Bleiberg H, Labianca R, Portier G, Tu D, et al. Adjuvant chemotherapy after potentially curative resection of metastases from colorectal cancer: A pooled analysis of two randomized trials. *J Clin Oncol* 2008; 26:4906-4911.
- 22) Sakamoto Y, Ohyama S, Yamamoto J, Yamada K, Seki M, Ohta K, et al. Surgical resection of liver

metastases of gastric cancer: an analysis of a 17-year experience with 22 patients. *Surgery* 2003; 133:507-11.

- 23) Koga R, Yamamoto J, Ohyama S, Saiura A, Seki M, Seto Y, et al. Liver resection for metastatic gastric cancer: experience with 42 patients including eight long-term survivors. *Jpn J Clin Oncol* 2007; 37:836-42.
- 24) Makino H, Kunisaki C, Izumisawa Y, Tokuhisa M, Oshima T, Nagano Y, et al. Indication for hepatic resection in the treatment of liver metastasis from gastric cancer. *Anticancer Res* 2010; 30:2367-76.
- 25) Komeda K, Hayashi M, Kubo S, Nagano H, Nakai T, Kaibori M, et al. High survival in patients operated for small isolated liver metastases from gastric cancer: a multi-institutional study. *World J Surg* 2014; 38:2692-7.
- 26) Ikari N, Taniguchi K, Serizawa A, Yamada T, Yamamoto M, Furukawa T, et al. A primary tumor of mixed histological type is a novel poor prognostic factor for patients undergoing resection of liver metastasis from gastric cancer. *J Hepatobiliary Pancreat Sci* 2017; 24:281-288.
- 27) Adam R, Delvart V, Pascal G, Veleanu A, Castaing D, Azoulay D, et al. Rescue surgery for unresectable colorectal liver metastases downstaged by chemotherapy: a model to predict long-term survival. *Ann Surg* 2004; 240: 644-657.
- 28) Nuzzo G, Giuliani F, Ardito F, Vellone M, Ardito F, Sarno G, et al. Liver resection for primarily unresectable colorectal metastases downsized by chemotherapy. *J Gastrointest Surg* 2007; 11: 318-324.
- 29) Kataoka K, Kanazawa A, Iwamoto S, Kato T, Nakajima A, Arimoto A. Does "conversion chemotherapy" really improve survival in metastatic colorectal cancer patients with liver-limited disease? *World J Surg* 2014; 38: 936-946.
- 30) Berger-Kulemann V, Schima W, Baroud S, Koelblinger C, Kaczirek K, Gruenberger T, et al.

Gadoxetic acid-enhanced 3.0 T MR imaging versus multidetector-row CT in the detection of colorectal metastases in fatty liver using intraoperative ultrasound and histopathology as a standard of reference. *Eur J Surg Oncol.* 2012; 38:670-6.

- 31) Koh DM, Collins DJ, Wallace T, Chau I, Riddell AM. Combining diffusion-weighted MRI with Gd-EOB-DTPA-enhanced MRI improves the detection of colorectal liver metastases. *Br J Radiol.* 2012; 85:980-9.
- 32) Arita J, Ono Y, Takahashi M, Inoue Y, Takahashi Y, Matsueda K, et al. Routine preoperative liver-specific magnetic resonance imaging does not exclude the necessity of contrast-enhanced intraoperative ultrasound in hepatic resection for colorectal liver metastasis. *Ann Surg.* 2015; 262:1086-91.
- 33) Cho JY, Lee YJ, Han HS, Yoon YS, Kim J, Choi Y, et al. Role of gadoxetic acid-enhanced magnetic resonance imaging in the preoperative evaluation of small hepatic lesions in patients with colorectal cancer. *World J Surg.* 2015; 39:1161-6.
- 34) Chung WS, Kim MJ, Chung YE, Kim YE, Park MS, Choi JY, et al. Comparison of gadoxetic acid-enhanced dynamic imaging and diffusion-weighted imaging for the preoperative evaluation of colorectal liver metastases. *J Magn Reson Imaging.* 2011; 34:345-53.
- 35) Colagrande S, Castellani A, Nardi C, Lorini C, Calistri L, Filippone A. The role of diffusion-weighted imaging in the detection of hepatic metastases from colorectal cancer: A comparison with unenhanced and Gd-EOB-DTPA enhanced MRI. *Eur J Radiol.* 2016; 85:1027-34.
- 36) Donati OF, Hany TF, Reiner CS, von Schulthess GK, Marincek B, Seifert B, et al. Value of retrospective fusion of PET and MR images in detection of hepatic metastases: comparison with 18F-FDG PET/CT and Gd-EOB-DTPA-enhanced MRI. *J Nucl Med.* 2010; 51:692-9.
- 37) Macera A, Lario C, Petracchini M, Gallo T, Regge D, Floriani I, et al. Staging of colorectal

liver metastases after preoperative chemotherapy. Diffusion-weighted imaging in combination with Gd-EOB-DTPA MRI sequences increases sensitivity and diagnostic accuracy. *Eur Radiol.* 2013; 23:739-47.

- 38) Rojas Llimpe FL, Di Fabio F, Ercolani G, Giampalma E, Cappelli A, Serra C, et al. Imaging in resectable colorectal liver metastasis patients with or without preoperative chemotherapy: results of the PROMETEO-01 study. *Br J Cancer.* 2014; 111:667-73.
- 39) Schulz A, Viktil E, Godt JC, Johansen CK, Dormagen JB, Holtedahl JE, et al. Diagnostic performance of CT, MRI and PET/CT in patients with suspected colorectal liver metastases: the superiority of MRI. *Acta Radiol.* 2016; 57:1040-8.
- 40) Sofue K, Tsurusaki M, Tokue H, Arai Y, Sugimura K. Gd-EOB-DTPA-enhanced 3.0 T MR imaging: quantitative and qualitative comparison of hepatocyte-phase images obtained 10 min and 20 min after injection for the detection of liver metastases from colorectal carcinoma. *Eur Radiol.* 2011; 21:2336-43.
- 41) Cantisani V, Ricci P, Erturk M, Pagliara E, Drudi F, Calliada F, et al. Detection of hepatic metastases from colorectal cancer: prospective evaluation of gray scale US versus SonoVue (R) low mechanical index real time-enhanced US as compared with multidetector-CT or Gd-BOPTA-MRI. *Ultraschall in Der Medizin.* 2010; 31:500-5.
- 42) Fioole B, de Haas RJ, Wicherts DA, Elias SG, Scheffers JM, van Hillegersberg R, et al. Additional value of contrast enhanced intraoperative ultrasound for colorectal liver metastases. *Eur J Radiol.* 2008; 67:169-76.
- 43) Garcia Vicente AM, Dominguez Ferreras E, Sanchez Perez V, Poblete Garcia VM, Villa Guzman JC, Jimenez Aragon F, et al. Response assessment of colorectal liver metastases with contrast enhanced CT/18F-FDG PET. *Eur J Radiol.* 2013;82: e255-61.
- 44) Lubezky N, Metser U, Geva R, Nakache R, Shmueli E, Klausner JM, et al. The role and

limitations of 18-fluoro-2-deoxy-D-glucose positron emission tomography (FDG-PET) scan and computerized tomography (CT) in restaging patients with hepatic colorectal metastases following neoadjuvant chemotherapy: comparison with operative and pathological findings. *J Gastrointest Surg.* 2007; 11:472-8.

- 45) Nanashima A, Takeshita H, Sawai T, Sumida Y, Abo T, Tanaka K, et al. Preoperative assessment of liver metastasis originating from colorectal carcinoma: is super paramagnetic iron oxide particles-magnetic resonance imaging (SPIO-MRI) useful for screening? *Hepatogastroenterology.* 2008; 55:1750-3.
- 46) Ramos E, Valls C, Martinez L, Llado L, Torras J, Ruiz S, et al. Preoperative staging of patients with liver metastases of colorectal carcinoma. Does PET/CT really add something to multidetector CT? *Ann Surg Oncol.* 2011; 18:2654-61.
- 47) Chen L, Zhang J, Zhang L, Bao J, Liu C, Xia Y, et al. Meta-analysis of gadoxetic acid disodium (Gd-EOB-DTPA)-enhanced magnetic resonance imaging for the detection of liver metastases. *PLoS One.* 2012;7: e48681.
- 48) Choi SH, Kim SY, Park SH, Kim KW, Lee JY, Lee SS, et al. Diagnostic performance of CT, gadoxetate disodium-enhanced MRI, and PET/CT for the diagnosis of colorectal liver metastasis: Systematic review and meta-analysis. *J Magn Reson Imaging.* 2018; 47:1237-50.
- 49) Zech CJ, Korpraphong P, Huppertz A, Denecke T, Kim MJ, Tanomkiat W, et al. Randomized multicentre trial of gadoxetic acid-enhanced MRI versus conventional MRI or CT in the staging of colorectal cancer liver metastases. *Br J Surg.* 2014; 101:613-21.
- 50) Achiam MP, Logager VB, Skjoldbye B, Moller JM, Lorenzen T, Rasmussen VL, et al. Preoperative CT versus diffusion weighted magnetic resonance imaging of the liver in patients with rectal cancer; a prospective randomized trial. *PeerJ.* 2016;4: e1532.

- Accepted Article
- 51) Zech CJ, Justo N, Lang A, Ba-Ssalamah A, Kim MJ, Rinde H, et al. Cost evaluation of gadoxetic acid-enhanced magnetic resonance imaging in the diagnosis of colorectal-cancer metastasis in the liver: Results from the VALUE Trial. *Eur Radiol*. 2016; 26:4121-30.
 - 52) Saing S, Haywood P, Duncan JK, Ma N, Cameron AL, Goodall S. Cost-effective imaging for resectability of liver lesions in colorectal cancer: an economic decision model. *ANZ J Surg*. 2018;88(6): E507-11.
 - 53) Tani K, Shindoh J, Akamatsu N, Arita J, Kaneko J, Sakamoto Y, et al. Management of disappearing lesions after chemotherapy for colorectal liver metastases: Relation between detectability and residual tumors. *J Surg Oncol*. 2018; 117:191-7.
 - 54) Park MJ, Hong N, Han K, Kim MJ, Lee YJ, Park YS, et al. Use of Imaging to predict complete response of colorectal liver metastases after chemotherapy: MR imaging versus CT imaging. *Radiology*. 2017; 284:423-31.
 - 55) Kim SS, Song KD, Kim YK, Kim HC, Huh JW, Park YS, et al. Disappearing or residual tiny (≤ 5 mm) colorectal liver metastases after chemotherapy on gadoxetic acid-enhanced liver MRI and diffusion-weighted imaging: Is local treatment required? *Eur Radiol*. 2017; 27:3088-96.
 - 56) Donadon M, Cescon M, Cucchetti A, Cimino M, Costa G, Pesi B, et al. Parenchymal-sparing surgery for the surgical treatment of multiple colorectal liver metastases is a safer approach than major hepatectomy not impairing patients' prognosis: A bi-Institutional propensity score-matched analysis. *Dig Surg*. 2018;35:342-349.
 - 57) Memeo R, de Blasi V, Adam R, Goéré D, Azoulay D, Ayav A, et al; French Colorectal Liver Metastases Working Group, Association Française de Chirurgie (AFC). Parenchymal-sparing hepatectomies (PSH) for bilobar colorectal liver metastases are associated with a lower morbidity and similar oncological results: a propensity score matching analysis. *HPB (Oxford)*.

2016; 18:781-90.

- 58) Lordan JT, Roberts JK, Hodson J, Isaac J, Muiersan P, Mirza DF, et al. Case-controlled study comparing peri-operative and cancer-related outcomes after major hepatectomy and parenchymal sparing hepatectomy for metastatic colorectal cancer. *HPB (Oxford)*. 2017; 19:688-694.
- 59) Mise Y, Aloia TA, Brudvik KW, Schwarz L, Vauthey JN, Conrad C. Parenchymal-sparing hepatectomy in colorectal liver metastasis improves salvageability and survival. *Ann Surg*. 2016; 263:146-52.
- 60) Hosokawa I, Allard MA, Mirza DF, Kaiser G, Barroso E, Lapointe R, et al. Outcomes of parenchyma-preserving hepatectomy and right hepatectomy for solitary small colorectal liver metastasis: A LiverMetSurvey study. *Surgery*. 2017; 162:223-232.
- 61) Matsumura M, Mise Y, Saiura A, Inoue Y, Ishizawa T, Ichida H, et al. Parenchymal-sparing hepatectomy does not increase intrahepatic recurrence in patients with advanced colorectal liver metastases. *Ann Surg Oncol*. 2016; 23:3718-3726.
- 62) Matsuki R, Mise Y, Saiura A, Inoue Y, Ishizawa T, Takahashi Y. Parenchymal-sparing hepatectomy for deep-placed colorectal liver metastases. *Surgery*. 2016; 160:1256-1263.
- 63) Fretland AA, Dagenborg VJ, Bjornelv GMW, Kazaryan AM, Kristiansen R, Fagerland MW, et al. Laparoscopic Versus Open Resection for Colorectal Liver Metastases: The OSLO-COMET Randomized Controlled Trial. *Ann Surg*. 2018; 267:199-207.
- 64) Robles-Campos R, Lopez-Lopez V, Brusadin R, Lopez-Conesa A, Gil-Vazquez PJ, Navarro-Barrios A, et al. Open versus minimally invasive liver surgery for colorectal liver metastases (LapOpHuva): a prospective randomized controlled trial. *Surg Endosc*. 2019; 33:3926-36.
- 65) Fretland AA, Dagenborg VJ, Waaler Bjornelv GM, Aghayan DL, Kazaryan AM, Barkhatov L,

et al. Quality of life from a randomized trial of laparoscopic or open liver resection for colorectal liver metastases. *Br J Surg*. 2019; 106:1372-80.

- 66) Beppu T, Wakabayashi G, Hasegawa K, Gotohda N, Mizuguchi T, Takahashi Y, et al. Long-term and perioperative outcomes of laparoscopic versus open liver resection for colorectal liver metastases with propensity score matching: a multi-institutional Japanese study. *J Hepatobiliary Pancreat Sci*. 2015; 22:711-20.
- 67) Cannon RM, Scoggins CR, Callender GG, McMasters KM, Martin RC 2nd. Laparoscopic versus open resection of hepatic colorectal metastases. *Surgery*. 2012; 152:567-73.
- 68) Cipriani F, Rawashdeh M, Stanton L, Armstrong T, Takhar A, Pearce NW, et al. Propensity score-based analysis of outcomes of laparoscopic versus open liver resection for colorectal metastases. *Br J Surg*. 2016; 103:1504-12.
- 69) Lewin JW, O'Rourke NA, Chiow AKH, Bryant R, Martin I, Nathanson LK, et al. Long-term survival in laparoscopic vs open resection for colorectal liver metastases: inverse probability of treatment weighting using propensity scores. *HPB (Oxford)*. 2016; 18:183-91.
- 70) Lin Q, Ye Q, Zhu D, Wei Y, Ren L, Zheng P, et al. Comparison of minimally invasive and open colorectal resections for patients undergoing simultaneous R0 resection for liver metastases: a propensity score analysis. *Int J Colorectal Dis*. 2015; 30:385-95.
- 71) Martinez-Cecilia D, Cipriani F, Vishal S, Ratti F, Tranchart H, Barkhatov L, et al. Laparoscopic versus open liver resection for colorectal metastases in elderly and octogenarian patients: A multicenter propensity score based analysis of short- and long-term outcomes. *Ann Surg*. 2017; 265:1192-200.
- 72) Tranchart H, Fuks D, Vigano L, Ferretti S, Paye F, Wakabayashi G, et al. Laparoscopic simultaneous resection of colorectal primary tumor and liver metastases: a propensity score matching analysis. *Surg Endosc*. 2016; 30:1853-62.

- Accepted Article
- 73) Allard MA, Cunha AS, Gayet B, Adam R, Goere D, Bachellier P, et al. Early and long-term oncological outcomes after laparoscopic resection for colorectal liver metastases: A propensity score-based analysis. *Ann Surg.* 2015; 262:794-802.
- 74) Ratti F, Fiorentini G, Cipriani F, Catena M, Paganelli M, Aldrighetti L. Laparoscopic vs open surgery for colorectal liver metastases. *JAMA Surg.* 2018; 153:1028-35.
- 75) Untereiner X, Cagniet A, Memeo R, Tzedakis S, Piardi T, Severac F, et al. Laparoscopic hepatectomy versus open hepatectomy for colorectal cancer liver metastases: comparative study with propensity score matching. *Hepatobiliary Surg Nutr.* 2016; 5:290-9.
- 76) Zeng Y, Tian M. Laparoscopic versus open hepatectomy for elderly patients with liver metastases from colorectal cancer. *J BUON.* 2016; 21:1146-52.
- 77) Syn NL, Kabir T, Koh YX, Tan HL, Wang LZ, et al. Survival advantage of laparoscopic versus open resection for colorectal liver metastases: A meta-analysis of individual patient data from randomized trials and propensity-score matched studies. *Ann Surg.* 2020; 272: 253-265.
- 78) Li J, Xi H, Cui J, Zhang K, Gao Y, Liang W, et al. Minimally invasive surgery as a treatment option for gastric cancer with liver metastasis: a comparison with open surgery. *Surg Endosc.* 2018; 32:1422-33.
- 79) Agcaoglu O, Aliyev S, Karabulut K, El-Gazzaz G, Aucejo F, Pelley R, et al. Complementary use of resection and radiofrequency ablation for the treatment of colorectal liver metastases: an analysis of 395 patients. *World J Surg.* 2013; 37:1333-9.
- 80) Gleisner AL, Choti MA, Assumpcao L, Nathan H, Schulick RD, Pawlik TM. Colorectal liver metastases: recurrence and survival following hepatic resection, radiofrequency ablation, and combined resection-radiofrequency ablation. *Arch Surg.* 2008; 143:1204-12.
- 81) Berber E, Tsinberg M, Tellioglu G, Simpfendorfer CH, Siperstein AE. Resection versus laparoscopic radiofrequency thermal ablation of solitary colorectal liver metastasis. *J*

Gastrointest Surg. 2008; 12:1967-72.

- 82) Hof J, Wertenbroek MW, Peeters PM, Widder J, Sieders E, de Jong KP. Outcomes after resection and/or radiofrequency ablation for recurrence after treatment of colorectal liver metastases. *Br J Surg*. 2016; 103:1055-62.
- 83) Kim KH, Yoon YS, Yu CS, Kim TW, Kim HJ, Kim PN, et al. Comparative analysis of radiofrequency ablation and surgical resection for colorectal liver metastases. *J Korean Surg Soc*. 2011; 81:25-34.
- 84) Ko S, Jo H, Yun S, Park E, Kim S, Seo H, et al. Comparative analysis of radiofrequency ablation and resection for resectable colorectal liver metastases. *World J Gastroenterol*. 2014; 20:525-31.
- 85) Lee KH, Kim HO, Yoo CH, Son BH, Park YL, Cho YK, et al. Comparison of radiofrequency ablation and resection for hepatic metastasis from colorectal cancer. *Korean J Gastroenterol*. 2012; 59:218-23.
- 86) Lee H, Heo JS, Cho YB, Yun SH, Kim HC, Lee WY, et al. Hepatectomy vs radiofrequency ablation for colorectal liver metastasis: a propensity score analysis. *World J Gastroenterol*. 2015; 21:3300-7.
- 87) McKay A, Fradette K, and Lipschitz J. Long-term outcomes following hepatic resection and radiofrequency ablation of colorectal liver metastases. *HPB Surg*. 2009:346863. doi: 10.1155/2009/346863. Epub 2010 Feb 1.
- 88) Park IJ, Kim HC, Yu CS, Kim PN, Won HJ, Kim JC. Radiofrequency ablation for metachronous liver metastasis from colorectal cancer after curative surgery. *Ann Surg Oncol*. 2008; 15:227-32.
- 89) Nathaniel P Reuter, Charles E Woodall, Charles R Scoggins, Kelly M McMasters, Robert C G Martin. Radiofrequency ablation vs. resection for hepatic colorectal metastasis:

therapeutically equivalent? J Gastrointest Surg. 2009; 13:486-91.

- 90) Abdalla EK, Vauthey JN, Ellis LM, Ellis V, Pollock R, Broglio KR, et al. Recurrence and outcomes following hepatic resection, radiofrequency ablation, and combined resection/ablation for colorectal liver metastases. Ann Surg. 2004; 239:818-25.
- 91) Nishiwada S, Ko S, Mukogawa T, Ishikawa H, Matsusaka M, Nakatani T, et al. Comparison between percutaneous radiofrequency ablation and surgical hepatectomy focusing on local disease control rate for colorectal liver metastases. Hepatogastroenterology. 2014; 61:436-41.
- 92) Shimizu T, Tanaka K, Makino H, Matsuo K, Ueda M, Nagano Y, et al. Microwave ablation for multiple bilobar liver tumors from colorectal cancer. Gan To Kagaku Ryoho. 2005; 32:1646-8.
- 93) Tanaka K, Shimada H, Nagano Y, Endo I, Sekido H, Togo S, et al. Outcome after hepatic resection versus combined resection and microwave ablation for multiple bilobar colorectal metastases to the liver. Surgery. 2006; 139:263-73.
- 94) Leblanc F, Fonck M, Brunet R, Becouarn Y, Mathoulin-Pélissier S, Evrard S, et al. Comparison of hepatic recurrences after resection or intraoperative radiofrequency ablation indicated by size and topographical characteristics of the metastases. Eur J Surg Oncol. 2008; 34:185-90.
- 95) Reissfelder C, Rahbari NN, Bejarano LU, Schmidt T, Kortess N, Kauczor HU, et al. Comparison of various surgical approaches for extensive bilateral colorectal liver metastases. Langenbecks Arch Surg. 2014; 399:481-91.
- 96) Boame N, Gresham G, Jonker D, Martel G, Balaa F, Asmis T. Use of chemotherapy and radiofrequency ablation to treat colorectal cancer metastases: a retrospective review of The Ottawa Hospital Cancer Centre over 7 years. Curr Oncol. 2014;21: e557-63.
- 97) Imai K, Allard MA, Castro Benitez C, Vibert E, Sa Cunha A, Cherqui D, et al. Long-term

outcomes of radiofrequency ablation combined with hepatectomy compared with hepatectomy alone for colorectal liver metastases. *Br J Surg.* 2017; 104:570-579.

- 98) Mima K, Beppu T, Chikamoto A, Miyamoto Y, Nakagawa S, Kuroki H, et al. Hepatic resection combined with radiofrequency ablation for initially unresectable colorectal liver metastases after effective chemotherapy is a safe procedure with a low incidence of local recurrence. *Int J Clin Oncol.* 2013; 18:847-55.
- 99) Ruers T, Punt C, Van Coevorden F, Pierie JP, Borel-Rinkes I, Ledermann JA, et al. Radiofrequency ablation combined with systemic treatment versus systemic treatment alone in patients with non-resectable colorectal liver metastases: a randomized EORTC Intergroup phase II study (EORTC 40004). *Ann Oncol.* 2012; 23:2619-26.
- 100) Ruers T, Van Coevorden F, Punt CJ, Pierie JE, Borel-Rinkes I, Ledermann JA, et al. Local treatment of unresectable colorectal liver metastases: results of a randomized phase II trial. *J Natl Cancer Inst.* 2017; 109:djx015.
- 101) Li J, Zhang K, Gao Y, Xi H, Cui J, Liang W, et al. Evaluation of hepatectomy and palliative local treatments for gastric cancer patients with liver metastases: a propensity score matching analysis. *Oncotarget*, 2017; 8: 61861-75.
- 102) Xiao YB, Zhang B, Wu YL. Radiofrequency ablation versus hepatic resection for breast cancer liver metastasis: a systematic review and meta-analysis. *J Zhejiang Univ Sci B.* 2018; 19:829-843.
- 103) Robbert S. P, Alette H. R, Laurien G. P. H. V, Aukje A. J. M, Hester J. S, Karin N, et al. Colorectal liver metastases: surgery versus thermal ablation (COLLISION) - a phase III single-blind prospective randomized controlled trial. *BMC Cancer.* 2018 15;18:821.
- 104) Takahashi H, Kahramangil B, Kose E, Berber E. A comparison of microwave thermosphere versus radiofrequency thermal ablation in the treatment of colorectal liver metastases. *HPB*

(Oxford). 2018; 20:1157-1162.

- 105) Fukami Y, Kaneoka Y, Maeda A, Takayama Y, Takahashi T, Uji M, et al. Adjuvant hepatic artery infusion chemotherapy after hemihepatectomy for gastric cancer liver metastases. *Int J Surg*. 2017; 46:79-84.
- 106) Qiu JL, Deng MG, Li W, Zou RH, Li BK, Zheng Y, et al. Hepatic resection for synchronous hepatic metastasis from gastric cancer. *Eur J Surg Oncol*. 2013; 39:694-700.
- 107) Tiberio GA, Roviello F, Donini A, de Manzoni G. Hepatic metastases from gastric cancer: A surgical perspective. *World J Gastroenterol*. 2015; 21:11489-92.
- 108) Shirasu H, Tsushima T, Kawahira M, Kawai S, Kawakami T, Kito Y, et al. Role of hepatectomy in gastric cancer with multiple liver-limited metastases. *Gastric cancer*. 2018; 21:338-44.
- 109) Tiberio GA, Ministrini S, Gardini A, Marrelli D, Marchet A, Cipollari C, et al. Factors influencing survival after hepatectomy for metastases from gastric cancer. *Eur J Surg Oncol*. 2016; 42:1229-35.
- 110) Grimes N, Devlin J, Dunne DF, Poston G, Fenwick S, Malik H. The role of hepatectomy in the management of metastatic gastric adenocarcinoma: a systematic review. *Surg Oncol*. 2014; 23:177-85.
- 111) Kerkar SP, Kemp CD, Avital I. Liver resections in metastatic gastric cancer. *HPB*. (Oxford) 2010; 12:589-96.
- 112) Tiberio GA, Baiocchi GL, Morgagni P, Marrelli D, Marchet A, Cipollari C, et al. Gastric cancer and synchronous hepatic metastases: is it possible to recognize candidates to R0 resection? *Ann Surg Oncol*. 2015; 22:589-96.
- 113) Takemura N, Saiura A, Koga R, Arita J, Yoshioka R, Ono Y, et al. Long-term outcomes after surgical resection for gastric cancer liver metastasis: an analysis of 64 macroscopically

complete resections. *Langenbecks Arch Surg.* 2012; 397:951-7.

- 114) Kodera Y, Fujitani K, Fukushima N, Ito S, Muro K, Ohashi N, et al. Surgical resection of hepatic metastasis from gastric cancer: a review and new recommendation in the Japanese gastric cancer treatment guidelines. *Gastric cancer.* 2014; 17:206-12.
- 115) Wang YN, Shen KT, Ling JQ, Gao XD, Hou YY, Wang XF, et al. Prognostic analysis of combined curative resection of the stomach and liver lesions in 30 gastric cancer patients with synchronous liver metastases. *BMC Surg.* 2012; 12:20.
- 116) Schildberg CW, Croner R, Merkel S, Schellerer V, Muller V, Yedibela S, et al. Outcome of operative therapy of hepatic metastatic stomach carcinoma: a retrospective analysis. *World J Surg.* 2012; 36:872-8.
- 117) Garancini M, Uggeri F, Degrate L, Nespoli L, Gianotti L, Nespoli A, et al. Surgical treatment of liver metastases of gastric cancer: is local treatment in a systemic disease worthwhile? *HPB (Oxford).* 2012; 14:209-15.
- 118) Miki Y, Fujitani K, Hirao M, Kurokawa Y, Mano M, Tsujie M, et al. Significance of surgical treatment of liver metastases from gastric cancer. *Anticancer Res.* 2012; 32:665-70.
- 119) Tsujimoto H, Ichikura T, Ono S, Sugawara H, Hiraki S, Sakamoto N, et al. Outcomes for patients following hepatic resection of metastatic tumors from gastric cancer. *Hepatol Int.* 2010; 4:406-13.
- 120) Cheon SH, Rha SY, Jeung HC, Im CK, Kim SH, Kim HR, et al. Survival benefit of combined curative resection of the stomach (D2 resection) and liver in gastric cancer patients with liver metastases. *Ann Oncol.* 2008; 19:1146-53.
- 121) Thelen A, Jonas S, Benckert C, Lopez-Hanninen E, Neumann U, Rudolph B, et al. Liver resection for metastatic gastric cancer. *Eur J Surg Oncol.* 2008; 34:1328-34.
- 122) Morise Z, Sugioka A, Hoshimoto S, Kato T, Ikeda M, Uyama I, et al. The role of hepatectomy

for patients with liver metastases of gastric cancer. *Hepatogastroenterology*. 2008; 55:1238-41.

- 123) Shinohara T, Maeda Y, Hamada T, Futakawa N. Survival benefit of surgical treatment for liver metastases from gastric cancer. *J Gastrointest Surg*. 2015; 19:1043-51.
- 124) Tatsubayashi T, Tanizawa Y, Miki Y, Tokunaga M, Bando E, Kawamura T, et al. Treatment outcomes of hepatectomy for liver metastases of gastric cancer diagnosed using contrast-enhanced magnetic resonance imaging. *Gastric cancer*. 2017; 20:387-93.
- 125) Guner A, Son T, Cho I, Kwon IG, An JY, Kim HI, et al. Liver-directed treatments for liver metastasis from gastric adenocarcinoma: comparison between liver resection and radiofrequency ablation. *Gastric cancer*. 2016; 19:951-60.
- 126) Seesing MF, Tielen R, van Hillegersberg R, van Coevorden F, de Jong KP, Nagtegaal ID, et al, Dutch Liver Surgery Working Group. Resection of liver metastases in patients with gastrointestinal stromal tumors in the imatinib era: A nationwide retrospective study. *Eur J Surg Oncol*. 2016; 42:1407-1413.
- 127) Brudvik KW, Patel SH, Roland CL, Conrad C, Torres KE, Hunt KK, Cormier JN, et al. Survival after resection of gastrointestinal stromal tumor and sarcoma liver metastases in 146 patients. *J Gastrointest Surg*. 2015; 19:1476-1483.
- 128) Cheung TT, Chok KS, Chan AC, Yau TC, Chan SC, Poon RT, et al. Analysis of long-term survival after hepatectomy for isolated liver metastasis of gastrointestinal stromal tumour. *ANZ J Surg*. 2014; 84:827-831.
- 129) Gomez D, Al-Mukthar A, Menon KV, Toogood GJ, Lodge JP, Prasad KR. Aggressive surgical resection for the management of hepatic metastases from gastrointestinal stromal tumours: A single centre experience. *HPB (Oxford)*. 2007; 9:64-70.
- 130) Machairas N, Prodromidou A, Molmenti E, Kostakis ID, Sotiropoulos GC. Management of

liver metastases from gastrointestinal stromal tumors: Where do we stand? J Gastrointest Oncol. 2017; 8:1100-1108.

- 131) Vassos N, Agaimy A, Hohenberger W, Croner RS. Management of liver metastases of gastrointestinal stromal tumors (GIST). Ann Hepatol. 2015; 14:531-539.
- 132) Shima Y, Horimi T, Ishikawa T, Ichikawa J, Okabayashi T, Nishioka Y, et al. Aggressive surgery for liver metastases from gastrointestinal stromal tumors. J Hepatobiliary Pancreat Surg. 2003; 10:77-80.
- 133) Turley RS, Peng PD, Reddy SK, Barbas AS, Geller DA, Marsh JW, et al. Hepatic resection for metastatic gastrointestinal stromal tumors in the tyrosine kinase inhibitor era. Cancer. 2012; 118:3571-3578.
- 134) Cananzi FC, Belgaumkar A, Lorenzi B, Mudan S. Liver surgery in the multidisciplinary management of gastrointestinal stromal tumour. ANZ J Surg. 2014; 84:937-942.
- 135) Du CY, Zhou Y, Song C, Wang YP, Jie ZG, He YL, et al. Is there a role of surgery in patients with recurrent or metastatic gastrointestinal stromal tumours responding to imatinib: A prospective randomised trial in China? Eur J Cancer. 2014; 50:1772-1778.
- 136) Bauer S, Rutkowski P, Hohenberger P, Miceli R, Fumagalli E, Siedlecki JA, et al. Long-term follow-up of patients with GIST undergoing metastasectomy in the era of imatinib -- analysis of prognostic factors (EORTC-STBSG collaborative study). Eur J Surg Oncol. 2014; 40:412-419.
- 137) Antonescu CR, Besmer P, Guo T, Arkun K, Hom G, Koryotowski B, et al. Acquired resistance to imatinib in gastrointestinal stromal tumor occurs through secondary gene mutation. Clin Cancer Res. 2005; 11:4182-4190.
- 138) Joensuu H, Eriksson M, Sundby Hall K, Hartmann JT, Pink D, Schutte J, Ramadori G, et al. One vs three years of adjuvant imatinib for operable gastrointestinal stromal tumor: A

randomized trial. JAMA. 2012; 307:1265-1272.

- 139) Raut CP, Wang Q, Manola J, Morgan JA, George S, Wagner AJ, et al. Cytoreductive surgery in patients with metastatic gastrointestinal stromal tumor treated with sunitinib malate. *Ann Surg Oncol*. 2010; 17:407-415.
- 140) Takahashi Y, Ebata T, Yokoyama Y, Igami T, Sugawara G, Mizuno T, et al. Surgery for recurrent biliary tract cancer: A single-center experience with 74 consecutive resections. *Ann Surg*. 2015; 262:121-9.
- 141) Bristow RE, Montz FJ, Lagasse LD, Leuchter RS, Karlan BY. Survival impact of surgical cytoreduction in stage IV epithelial ovarian cancer. *Gynecol Oncol*. 1999; 72:278-87.
- 142) Bristow RE, Tomacruz RS, Armstrong DK, Trimble EL, Montz FJ. Survival effect of maximal cytoreductive surgery for advanced ovarian carcinoma during the platinum era: a meta-analysis. *J Clin Oncol*. 2002; 20:1248-1259.
- 143) Tian WJ, Jiang R, Cheng X, Tang J, Xing Y, Zang RY. Surgery in recurrent epithelial ovarian cancer: benefits on Survival for patients with residual disease of 0.1-1 cm after secondary cytoreduction. *J Surg Oncol*. 2010; 101:244-250
- 144) Crawford SC, Vasey PA, Paul J, Hay A, Davis JA, Kaye SB. Does aggressive surgery only benefit patients with less advanced ovarian cancer? Results from an international comparison within the SCOTROC-1 Trial. *J Clin Oncol*. 2005; 23:8802-11.
- 145) Abood G, Bowen M, Potkul R, Aranha G, Shoup M. Hepatic resection for recurrent metastatic ovarian cancer. *Am J Surg*. 2008; 195:370-3.
- 146) Niu GC, Shen CM, Cui W, Li Q. Hepatic resection is safe for metachronous hepatic metastases from ovarian cancer. *Cancer Biol Med*. 2012; 9:182-7.
- 147) Kolev V, Pereira EB, Schwartz M, Sarpel U, Roayaie S, Labow D, et al. The role of liver resection at the time of secondary cytoreduction in patients with recurrent ovarian cancer. *Int*

J Gynecol Cancer. 2014; 24:70-74.

- 148) Merideth MA, Cliby WA, Keeney GL, Lesnick TG, Nagorney DM, Podratz KC. Hepatic resection for metachronous metastases from ovarian carcinoma. *Gynecol Oncol.* 2003; 89:16-21.
- 149) Neumann UP, Fotopoulou C, Schmeding M, Thelen A, Papanikolaou G, Braicu EI, et al. Clinical outcome of patients with advanced ovarian cancer after resection of liver metastases. *Anticancer Res.* 2012;32:4517-21.
- 150) Bacalbasa N, Dima S, Brasoveanu V, David L, Balescu I, Purnichescu-Purtan R, Popescu I. Liver resection for ovarian cancer liver metastases as part of cytoreductive surgery is safe and may bring survival benefit. *World J Surg Oncol.* 2015; 13:235.
- 151) Gasparri ML, Grandi G, Bolla D, Gloor B, Imboden S, Panici PB, et al. Hepatic resection during cytoreductive surgery for primary or recurrent epithelial ovarian cancer. *J Cancer Res Clin Oncol.* 2016; 142:1509-20.
- 152) Adam R, Chiche L, Aloia T, Elias D, Salmon R, Rivoire M, et al. Hepatic resection for noncolorectal nonendocrine liver metastases: analysis of 1,452 patients and development of a prognostic model. *Ann Surg.* 2006; 244:524-35.
- 153) Takada T, Yasuda H, Amano H, Yoshida M, and Uchida T. Simultaneous hepatic resection with pancreato-duodenectomy for metastatic pancreatic head carcinoma: does it improve survival? *Hepatogastroenterology.* 1997; 44:567-73.
- 154) Gleisner AL, Assumpcao L, Cameron JL, Wolfgang CL, Choti MA, Herman JM, et al. Is resection of periampullary or pancreatic adenocarcinoma with synchronous hepatic metastasis justified? *Cancer.* 2007; 110:2484-92.
- 155) Shrikhande SV, Kleeff J, Reiser C, Weitz J, Hinz U, Esposito I, et al. Pancreatic resection for M1 pancreatic ductal adenocarcinoma. *Ann Surg Oncol.* 2007; 14:118-27.

- 156) Seelig SK, Burkert B, Chromik AM, Tannapfel A, Uhl W, and Seelig MH. Pancreatic resections for advanced M1-pancreatic carcinoma: the value of synchronous metastasectomy. *HPB Surg.* 2010; 2010:579-672.
- 157) Klein F, Puhl G, Guckelberger O, Pelzer U, Pullankavumkal JR, Guel S, et al. The impact of simultaneous liver resection for occult liver metastases of pancreatic adenocarcinoma. *Gastroenterol Res Pract.* 2012; 2012:939350.
- 158) Tachezy M, Gebauer F, Janot M, Uhl W, Zerbi A, Montorsi M, et al. Synchronous resections of hepatic oligometastatic pancreatic cancer: Disputing a principle in a time of safe pancreatic operations in a retrospective multicenter analysis. *Surgery.* 2016; 160:136-144.
- 159) Andreou A, Knitter S, Klein F, Malinka T, Schmelzle M, Struecker B, et al. The role of hepatectomy for synchronous liver metastases from pancreatic adenocarcinoma. *Surg Oncol.* 2018; 27:688-694.
- 160) de Jong MC, Tsai S, Cameron JL, Wolfgang CL, Hirose K, van Vledder MG, et al. Safety and efficacy of curative intent surgery for peri-ampullary liver metastasis. *J Surg Oncol.* 2010; 102:256-63.
- 161) Schiergens TS, Luning J, Renz BW, Thomas M, Pratschke S, Feng H, et al. Liver resection for non-colorectal non-neuroendocrine metastases: Where do we stand today compared to colorectal cancer? *J Gastrointest Surg.* 2016; 20:1163-72.
- 162) Hackert T, Niesen W, Hinz U, Tjaden C, Strobel O, Ulrich A, et al. Radical surgery of oligometastatic pancreatic cancer. *Eur J Surg Oncol.* 2017; 43:358-363.
- 163) Crippa S, Bittoni A, Sebastiani E, Partelli S, Zanon S, Lanese A, et al. Is there a role for surgical resection in patients with pancreatic cancer with liver metastases responding to chemotherapy? *Eur J Surg Oncol.* 2016; 42:1533-9.
- 164) Frigerio I, Regi P, Giardino A, Scopelliti F, Girelli R, Bassi C, et al. Downstaging in stage IV

pancreatic cancer: A new population eligible for surgery? *Ann Surg Oncol.* 2017; 24:2397-2403.

- 165) Ruiz A, van Hillegersberg R, Siesling S, Castro-Benitez C, Sebah M, Wicherts DA, et al. Surgical resection versus systemic therapy for breast cancer liver metastases: Results of a European case matched comparison. *Eur J Cancer.* 2018; 95:1-10.
- 166) Abbas H, Erridge S, Sodergren MH, Papoulas M, Nawaz A, Menon K, et al. Breast cancer liver metastases in a UK tertiary centre: Outcomes following referral to tumour board meeting. *Int J Surg.* 2017; 44:152-159.
- 167) Mariani P, Servois V, De Rycke Y, Bennett SP, Feron JG, Almubarak MM, et al. Liver metastases from breast cancer: Surgical resection or not? A case-matched control study in highly selected patients. *Eur J Surg Oncol.* 2013; 39:1377-83.
- 168) Sadot E, Lee SY, Sofocleous CT, Solomon SB, Gönen M, Kingham TP, et al. Hepatic resection or ablation for isolated breast cancer liver metastasis: A case-control study with comparison to medically treated patients. *Ann Surg.* 2016; 264:147-154.
- 169) Margonis GA, Buettner S, Sasaki K, Kim Y, Ratti F, Russolillo N, et al. The role of liver-directed surgery in patients with hepatic metastasis from primary breast cancer: a multi-institutional analysis. *HPB (Oxford).* 2016; 18:700-5.
- 170) Ehrl D, Rothaug K, Hempel D, Rau HG. Importance of liver resection in case of hepatic breast cancer metastases. *Hepatogastroenterology.* 2013; 60:2026-33.
- 171) Adam R, Aloia T, Krissat J, Bralet MP, Paule B, Giacchetti S, Delvart V, et al. Is liver resection justified for patients with hepatic metastases from breast cancer? *Ann Surg.* 2006; 244:897-907.
- 172) Thelen A, Benckert C, Jonas S, Lopez-Hänninen E, Sehouli J, Neumann U, et al. Liver resection for metastases from breast cancer. *J Surg Oncol.* 2008; 97:25-9.

- 173) Abbott DE, Brouquet A, Mittendorf EA, Andreou A, Meric-Bernstam F, Valero V, et al. Resection of liver metastases from breast cancer: estrogen receptor status and response to chemotherapy before metastasectomy define outcome. *Surgery*. 2012; 151:710-6.
- 174) Bacalbasa N, Dima SO, Purtan-Purnichescu R, Herlea V, Popescu I. Role of surgical treatment in breast cancer liver metastases: a single center experience. *Anticancer Res*. 2014; 34:5563-8.
- 175) Musunuru S, Chen H, Rajpal S, Stephani N, McDermott JC, Holen K, et al. Metastatic neuroendocrine hepatic tumors: resection improves survival. *Arch Surg*. 2006; 141:1000-4.
- 176) Chen H, Hardacre JM, Uzar A, Cameron JL, Choti MA. Isolated liver metastases from neuroendocrine tumors: does resection prolong survival? *J Am Coll Surg*. 1998; 187:88-92.
- 177) Touzios JG, Kiely JM, Pitt SC, Rilling WS, Quebbeman EJ, Wilson SD, et al. Neuroendocrine hepatic metastases: does aggressive management improve survival? *Ann Surg*. 2005; 241:776-83.
- 178) Chamberlain RS, Canes D, Brown KT, Saltz L, Jarnagin W, Fong Y, Blumgart LH. Hepatic neuroendocrine metastases: does intervention alter outcomes? *J Am Coll Surg*. 2000; 190:432-45.
- 179) Osborne DA, Zervos EE, Strosberg J, Boe BA, Malafa M, Rosemurgy AS, et al. Improved outcome with cytoreduction versus embolization for symptomatic hepatic metastases of carcinoid and neuroendocrine tumors. *Ann Surg Oncol*. 2006; 13:572-81.
- 180) Mayo SC, de Jong MC, Bloomston M, Pulitano C, Clary BM, Reddy SK, et al. Surgery versus intra-arterial therapy for neuroendocrine liver metastasis: a multicenter international analysis. *Ann Surg Oncol*. 2011; 18:3657-65.
- 181) Yao KA, Talamonti MS, Nemcek A, Angelos P, Chrisman H, Skarda J, et al. Indications and results of liver resection and hepatic chemoembolization for metastatic gastrointestinal

neuroendocrine tumors. *Surgery*. 2001; 130:677-82.

- 182) Fairweather M, Swanson R, Wang J, Brais LK, Dutton T, Kulke MH, et al. Management of neuroendocrine tumor liver metastases: Long-term outcomes and prognostic factors from a large prospective database. *Ann Surg Oncol*. 2017; 24:2319-2325.
- 183) Partelli S, Inama M, Rinke A, Begum N, Valente R, Fendrich V, et al. Long-term outcomes of surgical management of pancreatic neuroendocrine tumors with synchronous liver metastases. *Neuroendocrinology*. 2015; 102:68-76.
- 184) Landry CS, Scoggins CR, McMasters KM, Martin RC 2nd. Management of hepatic metastasis of gastrointestinal carcinoid tumors. *J Surg Oncol*. 2008; 97:253-8.
- 185) Grazi GL, Cescon M, Pierangeli F, Ercolani G, Gardini A, Cavallari A, et al. Highly aggressive policy of hepatic resections for neuroendocrine liver metastases. *Hepatogastroenterology*. 2000; 47:481-6.
- 186) Morgan RE, Pommier SJ, Pommier RF. Expanded criteria for debulking of liver metastasis also apply to pancreatic neuroendocrine tumors. *Surgery*. 2018; 163:218-225.
- 187) Kobayashi S, Beppu T, Honda G, Yamamoto M, Takahashi K, Endo I, et al. Survival benefit of and indications for adjuvant chemotherapy for resected colorectal liver metastases-a Japanese Nationwide Survey. *J Gastrointest Surg* 2020; 24:1244-1260.
- 188) Hatano E, Okuno M, Nakamura K, Ishii T, Seo S, Taura K, et al. Conversion to complete resection with mFOLFOX6 with bevacizumab or cetuximab based on K-ras status for unresectable colorectal liver metastasis (BECK study). *J Hepatobiliary Pancreat Sci* 2015; 22: 634-645.
- 189) Morohashi H, Yokoyama H, Akasaka H, Sakamoto Y, Koyama M, Murata A, et al. Conversion therapy for synchronous colorectal liver metastases. *Gan To Kagaku Ryoho* 2013; 40: 1665-67.

- 190) Kaibori M, Iwamoto S, Ishizaki M, Matsui K, Saito T, Yoshioka K, et al. Hepatic resection after neoadjuvant therapy for initially unresectable colorectal liver metastases. *Gan To Kagaku Ryoho* 2009; 36: 2579-82.
- 191) Ychou M, Rivoire M, Thezenas S, Quenet F, Delpero JR, Rebischung C, et al. A randomized phase II trial of three intensified chemotherapy regimens in first-line treatment of colorectal cancer patients with initially unresectable or not optimally resectable liver metastases. The METHEP trial. *Ann Surg Oncol* 2013; 20: 4289-97.
- 192) Wanis KN, Ardiles V, Alvarez FA, Tun-Abraham ME, Linehan D, de Santibañes E, et al. Intermediate-term survival and quality of life outcomes in patients with advanced colorectal liver metastases undergoing associating liver partition and portal vein ligation for staged hepatectomy. *Surgery* 2018; 163: 691-7.
- 193) Koch C, Schmidt N, Winkelmann R, Eichler K, Pession U, Bechstein WO, et al. Anti-EGF receptor-based conversion chemotherapy in RAS wild-type colorectal cancer patients: Impact on survival and resection rates. *Digestion* 2018; 98: 263-9.
- 194) Kawamura J, Yazawa T, Sumida K, Kida Y, Ogawa R, Tani M, et al. Clinical efficacy of liver resection after downsizing systemic chemotherapy for initially unresectable liver metastases. *World J Surg Oncol* 2016; 14: 56.
- 195) Beppu T, Miyamoto Y, Sakamoto Y, Imai K, Nitta H, Hayashi H, et al. Chemotherapy and targeted therapy for patients with initially unresectable colorectal liver metastases, focusing on conversion hepatectomy and long-term survival. *Ann Surg Oncol* 2014; 21 Suppl 3: S405-413.
- 196) Galizia G, De Vita F, Lieto E, Zamboli A, Morgillo F, Castellano P, et al. Conversion chemotherapy followed by hepatic resection in colorectal cancer with initially unresectable liver-limited metastases. *Oncol Rep* 2013; 30: 2992-8.

- 197) Devaud N, Kanji ZS, Dhani N, Grant RC, Shoushtari H, Serrano PE, et al. Liver resection after chemotherapy and tumour downsizing in patients with initially unresectable colorectal cancer liver metastases. *HPB (Oxford)* 2014; 16: 475-80.
- 198) Beppu T, Hayashi N, Masuda T, Komori H, Horino K, Hayashi H, et al. FOLFOX enables high resectability and excellent prognosis for initially unresectable colorectal liver metastases. *Anticancer Res* 2010; 30: 1015-20.
- 199) Masi G, Loupakis F, Pollina L, Vasile E, Cupini S, Sergio Ricci S, et al. Long-term outcome of initially unresectable metastatic colorectal cancer patients treated with 5-fluorouracil/leucovorin, oxaliplatin, and irinotecan (FOLFOXIRI) followed by radical surgery of metastases. *Ann Surg* 2009; 249: 420-5.
- 200) Andreou A, Viganò L, Zimmitti G, Seehofer D, Dreyer M, Pascher A, et al. Response to preoperative chemotherapy predicts survival in patients undergoing hepatectomy for liver metastases from gastric and esophageal cancer. *J Gastrointest Surg* 2014; 18:1974-86.
- 201) Takayanagi R, Takano S, Sugiura K, Yoshitomi H, Furukawa K, Takayashiki T, et al. Successful radical surgical resection of initially unresectable intrahepatic cholangiocarcinoma by downsizing chemotherapy with gemcitabine plus cisplatin: a case report. *Surg Case Rep* 2017; 3: 116.

Figure Legends

Fig. 1 Flowchart for the management of liver metastases from extrahepatic primary cancers

Fig. 2

Meta-analysis of the diagnostic value of EOB-MRI vs. CT for the diagnosis of liver metastases.

Fig3

Summary receiver operating characteristics curve from the meta-analysis of the diagnostic value of

EOB-MRI vs. CT.

Fig. 4

Meta-analyses of survival and complication rates for parenchymal-sparing versus major hepatectomy

- a. Five-year overall survival rate
- b. Three-year recurrence-free survival rate
- c. Complication rate (Clavien-Dindo ≥ 3)

Fig. 5. Meta-analysis of 11 studies using propensity score matching for liver resections in patients with CRLM

- a: Operative time
- b: Intraoperative blood loss
- c: Morbidity (Clavien-Dindo classification ≥ 3)
- d: Postoperative hospital stay

Fig. 6. Outcomes for the treatment of multiple CRLMs comparing hepatic resection (HR) with ablative therapy (ABT) and HR versus HR in combination with ablation therapy (HRABT)

- a. Five-year overall survival
- b. Three-year disease-free survival
- c. Local recurrence rate
- d. Three-year overall survival (HR vs HRABT)

Fig. 7. A meta-analysis of the 5-year survival rate from 3 randomized phase III trials of patients undergoing hepatic resection for liver metastases from breast cancer

Fig. 8 A meta-analysis of patients undergoing hepatic resection for liver metastases from GEP-NETs.

- a. The five-year overall survival rate is significantly better in the hepatectomy group
- b. The symptom relief rate is significantly better in hepatectomy group
- c. No significant difference was observed in the post-treatment complication rate.

Fig. 9 Meta-analyses of the 5-year survival rate for patients receiving chemotherapy after hepatectomy.

- a. A meta-analysis of the 5-year survival rate for patients with colorectal cancer metastases to liver from 3 randomized phase III trials
- b. A meta-analysis of 5-year survival rate for patients with gastric cancer metastases to liver from 5 retrospective cohort studies

Table 1. Inclusion and exclusion criteria of 2 RCTs comparing laparoscopic liver resection with open liver resection (modified from references 63 and 64).

	Inclusion criteria	Exclusion criteria
Fretland AA. Ann Surg 2018	<ul style="list-style-type: none"> • PSH (less than 3 segments) • Scheduled for concomitant ablation • Vascular or biliary reconstruction • Repeat hepatectomy • Synchronous resection of a primary tumor 	<ul style="list-style-type: none"> • MH (3 or more segments)
Robles-Campos R. Surg Endosc 2019	<ul style="list-style-type: none"> • PSH • Segmentectomy (1–8) • Right posterior sectionectomy • Left lateral sectionectomy • Left hepatectomy • Tumor size < 10cm 	<ul style="list-style-type: none"> • Right hepatectomy • Extended left/right hepatectomy • Two-stage liver resection • Repeat hepatectomy • Synchronous resection of a primary tumor • Disseminated disease (adrenal metastasis, peritoneal implants, metastases close to major vessels, non-resectable extrahepatic disease)
PSH: parenchymal-sparing hepatectomy; MH: major hepatectomy		

Table 2. Outcomes of simultaneous resection for pancreatic cancer with synchronous liver metastases

Author	Study period	N	MST (m)	5-y OS (m)	Morbidity (%)	Mortality (%)
Takada ¹⁵³	1981-1995	11	6	0	NA	9
Gleinsner ¹⁵⁴	1995-2005	22	5.9	0	46	9
Shrikhande ¹⁵⁵	2001-2005	11	11.4	NA	24	0
Seelig ¹⁵⁶	2004-2007	14	10.6	NA	45	0
Klein ¹⁵⁷	2004-2009	22	7	0	18	0
Tachezy ¹⁵⁸	1994-2014	69	14.5	5.8	68	1
Andreou ¹⁵⁹	1993-2015	76	<12	7	50	5

MST: median survival time; OS: overall survival; NA: not available

Flowchart of the management of Liver metastases from extrahepatic primary cancers



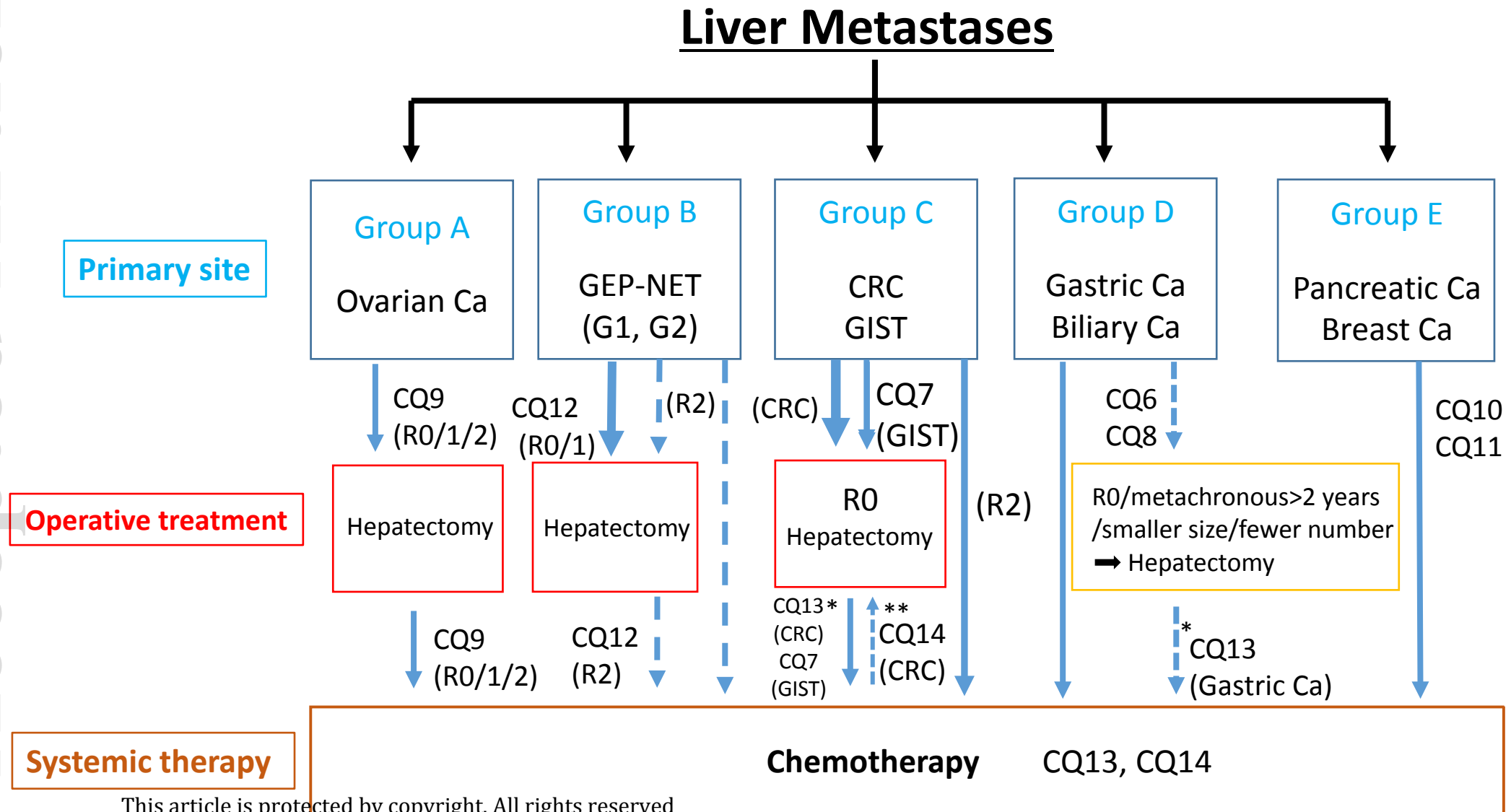

This article is protected by copyright. All rights reserved

Dotted line means recommendation based on case studies * Adjuvant therapy ** If chemotherapy is effective, conversion surgery should be considered

CQ: clinical question; GIST: gastrointestinal tumor; GEP-NET: gastroenteropancreatic neuroendocrine tumor; CRC: colorectal cancer; Ca: cancer

Fig. 2

Meta-analysis of the diagnostic value of EOB-MRI vs. CT for the diagnosis of liver metastases.

MRI

Study	TP	FP	FN	TN	Sensitivity (95% CI)	Specificity (95% CI)	Sensitivity (95% CI)	Specificity (95% CI)
Arita 2015 ⁽³²⁾	232	3	48	10	0.83 [0.78, 0.87]	0.77 [0.46, 0.95]		
berger-kulemann 2012 ⁽³⁰⁾	66	2	2	19	0.97 [0.90, 1.00]	0.90 [0.70, 0.99]		
Cho 2015 ⁽³³⁾	10	1	6	104	0.63 [0.35, 0.85]	0.99 [0.95, 1.00]		
chung 2011 ⁽³⁴⁾	78	6	0	22	1.00 [0.95, 1.00]	0.79 [0.59, 0.92]		
colagrande 2016 ⁽³⁵⁾	113	2	3	17	0.97 [0.93, 0.99]	0.89 [0.67, 0.99]		
donati 2010 ⁽³⁶⁾	50	0	5	30	0.91 [0.80, 0.97]	1.00 [0.88, 1.00]		
koh 2012 ⁽³¹⁾	301	4	9	103	0.97 [0.95, 0.99]	0.96 [0.91, 0.99]		
marcera 2013 ⁽³⁷⁾	106	1	38	21	0.74 [0.66, 0.81]	0.95 [0.77, 1.00]		
rojas 2014 ⁽³⁸⁾	83	7	9	5	0.90 [0.82, 0.95]	0.42 [0.15, 0.72]		
rojas 2014 ⁽³⁸⁾	44	0	3	5	0.94 [0.82, 0.99]	1.00 [0.48, 1.00]		
schulz 2015 ⁽³⁹⁾	126	27	14	175	0.90 [0.84, 0.94]	0.87 [0.81, 0.91]		
sofue 2011 ⁽⁴⁰⁾	83	7	5	49	0.94 [0.87, 0.98]	0.88 [0.76, 0.95]		

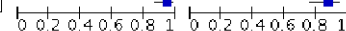

**CT**

Study	TP	FP	FN	TN	Sensitivity (95% CI)	Specificity (95% CI)	Sensitivity (95% CI)	Specificity (95% CI)
Arita 2015 ⁽³²⁾	227	3	53	10	0.81 [0.76, 0.85]	0.77 [0.46, 0.95]		
berger-kulemann 2012 ⁽³⁰⁾	49	4	19	17	0.72 [0.60, 0.82]	0.81 [0.58, 0.95]		
cantisani 2010 ⁽⁴¹⁾	384	4	46	26	0.89 [0.86, 0.92]	0.87 [0.69, 0.96]		
fiiole 2008 ⁽⁴²⁾	84	15	53	46	0.61 [0.53, 0.70]	0.75 [0.63, 0.86]		
garcia 2013 ⁽⁴³⁾	105	0	10	5	0.91 [0.85, 0.96]	1.00 [0.48, 1.00]		
lubezky 2007 ⁽⁴⁴⁾	64	6	35	18	0.65 [0.54, 0.74]	0.75 [0.53, 0.90]		
nanashima 2008 ⁽⁴⁵⁾	92	18	3	15	0.97 [0.91, 0.99]	0.45 [0.28, 0.64]		
ramos 2011 ⁽⁴⁶⁾	161	28	33	3	0.83 [0.77, 0.88]	0.10 [0.02, 0.26]		
rojas 2014 ⁽³⁸⁾	53	1	5	7	0.91 [0.81, 0.97]	0.88 [0.47, 1.00]		
rojas 2014 ⁽³⁸⁾	74	7	22	5	0.77 [0.67, 0.85]	0.42 [0.15, 0.72]		
schulz 2015 ⁽³⁹⁾	95	12	45	190	0.68 [0.59, 0.75]	0.94 [0.90, 0.97]		

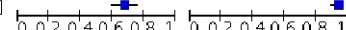

Fig3

Summary receiver operating characteristics curve from the meta-analysis of the diagnostic value of EOB-MRI vs. CT.

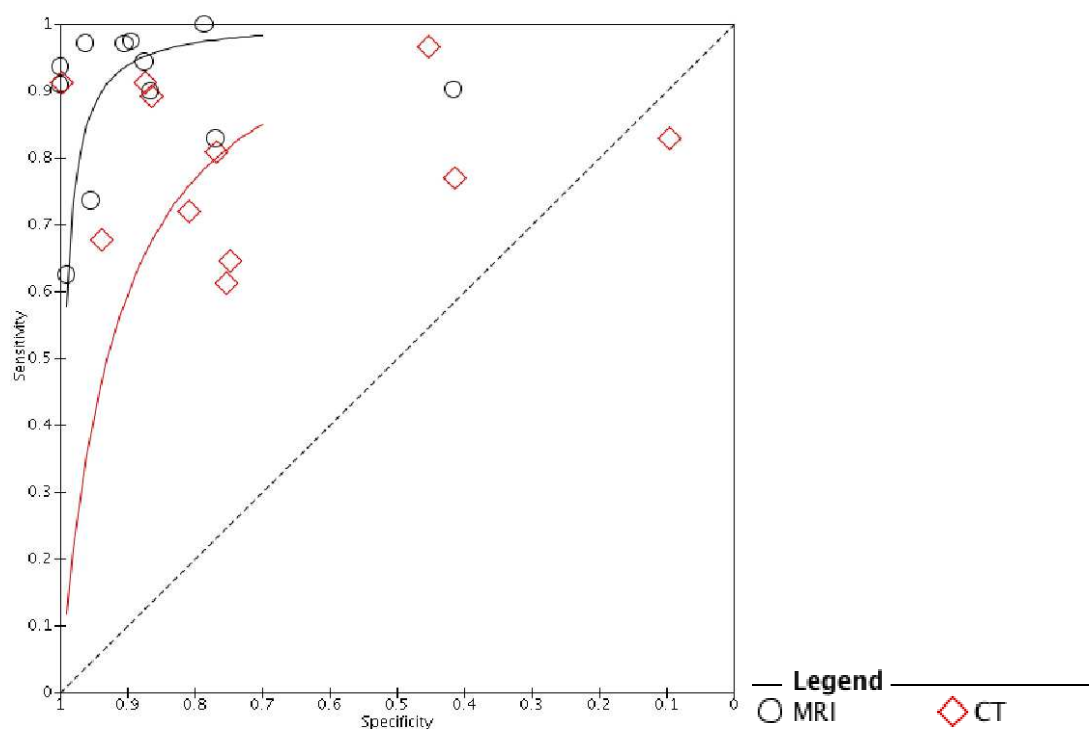

Fig. 4

Meta-analyses of survival and complication rates for parenchymal-sparing versus major hepatectomy

a. Five-year overall survival rate



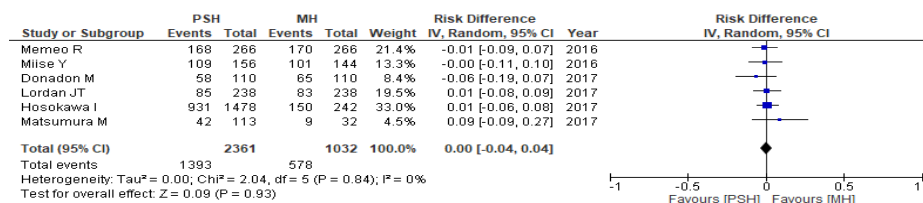

b. Three-year recurrence-free survival rate



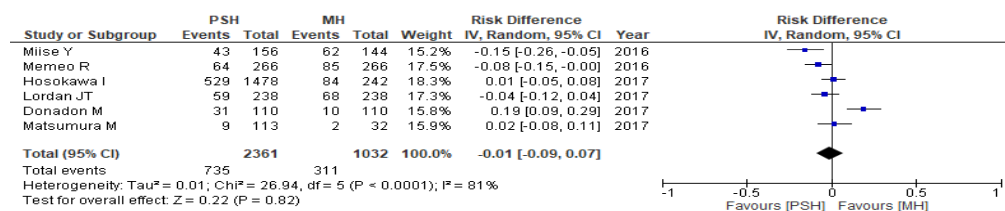

c. Complication rate (Clavien-Dindo ≥3)

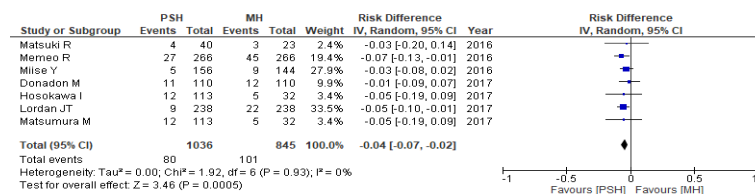

Fig. 5. Meta-analysis of 11 studies using propensity score matching for liver resections in patients with CRLM

a: Operative time



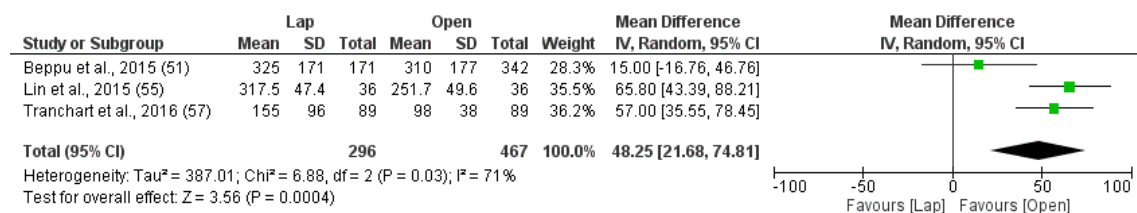

b: Intraoperative blood loss



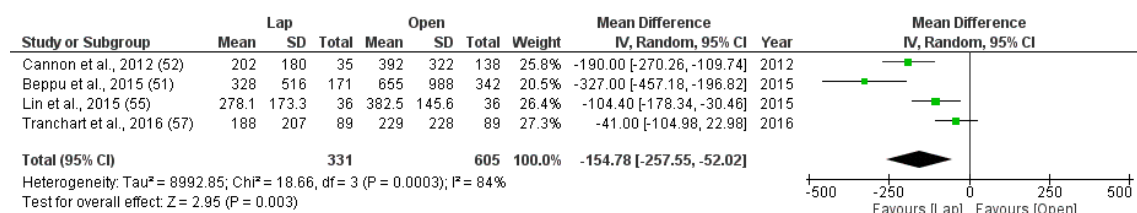

c: Morbidity (Clavien-Dindo classification ≥ 3)



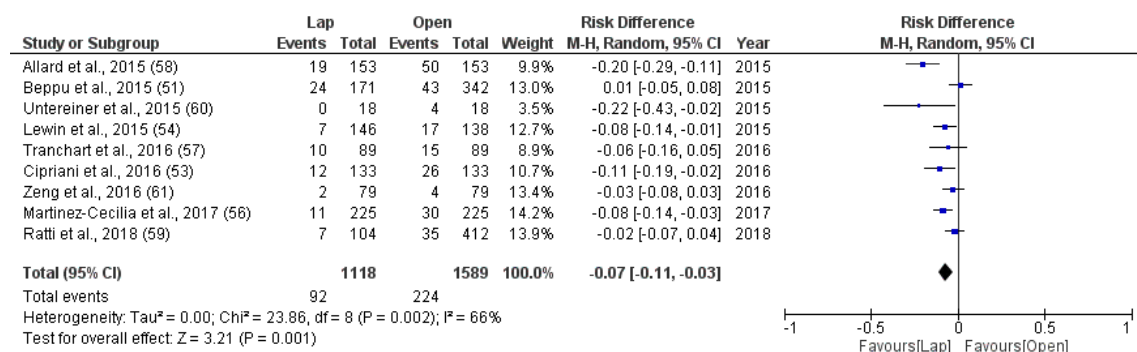

d: Postoperative hospital stay

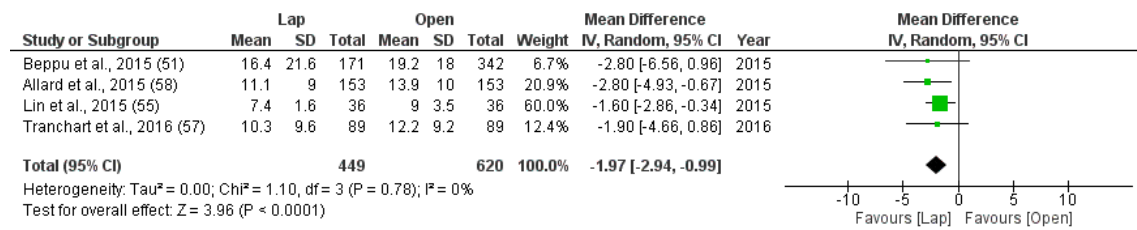

Fig. 6. Outcomes for the treatment of multiple CRLMs comparing hepatic resection (HR) with ablative therapy (ABT) and HR versus HR in combination with ablation therapy (HRABT)

a. Five-year overall survival



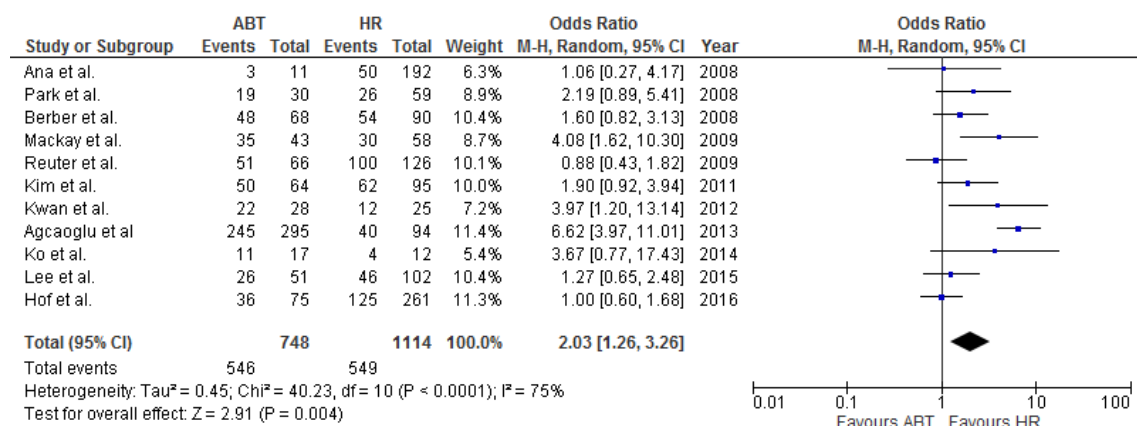

b. Three-year disease-free survival



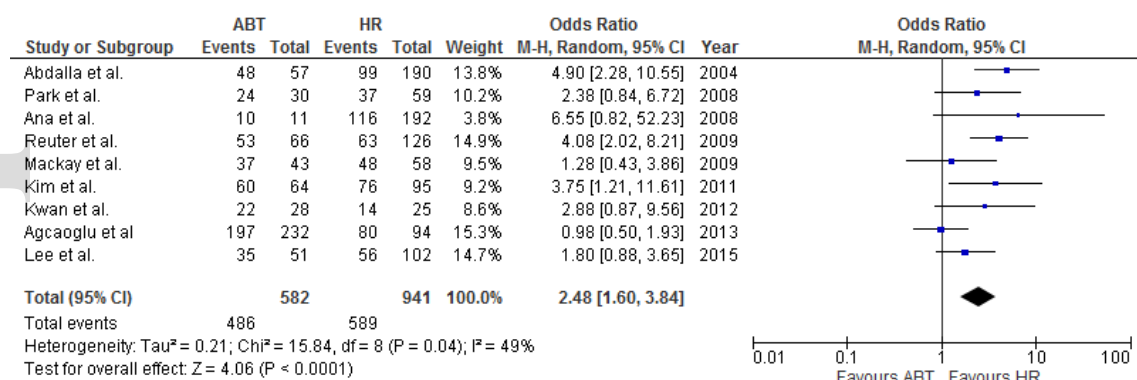

c. Local recurrence rate



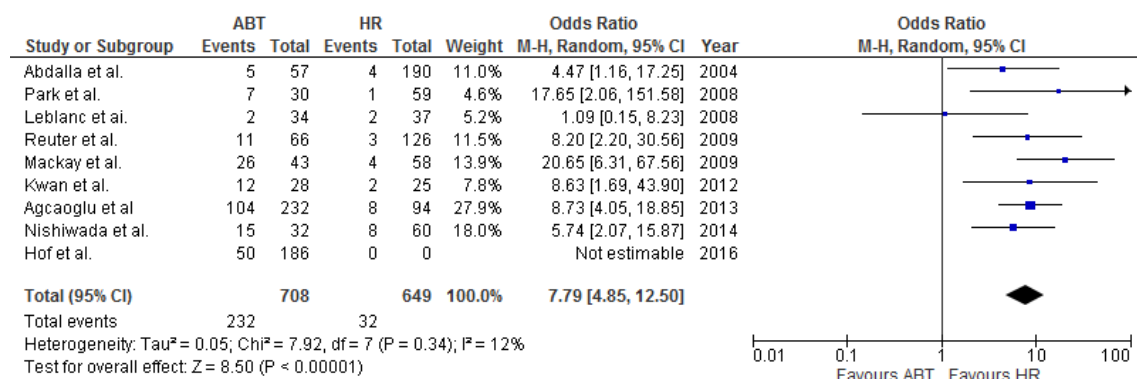

d. Three-year overall survival (HR vs HRABT)

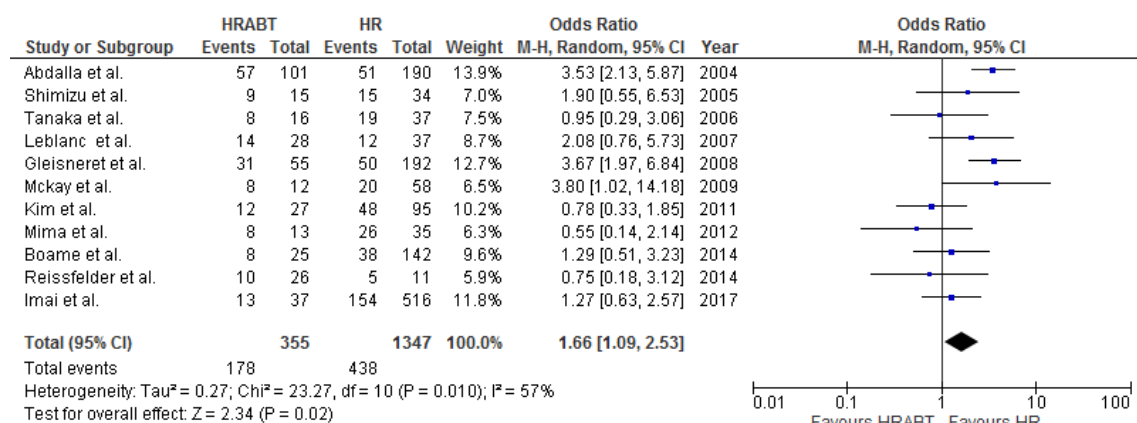

Fig. 7. A meta-analysis of the 5-year survival rate from 3 randomized phase III trials of patients undergoing hepatic resection for liver metastases from breast cancer

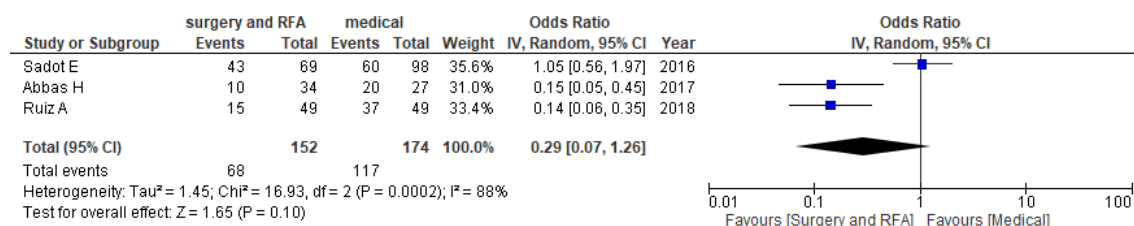

Fig. 8 A meta-analysis of patients undergoing hepatic resection for liver metastases

from GEP-NETs.

a. The five-year overall survival rate is significantly better in the hepatectomy group



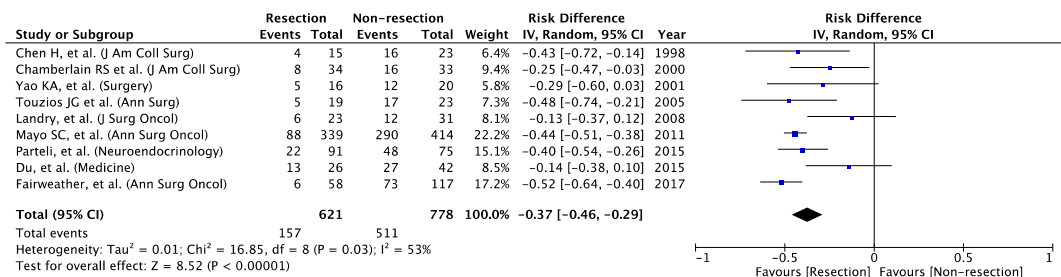

b. The symptom relief rate is significantly better in hepatectomy group



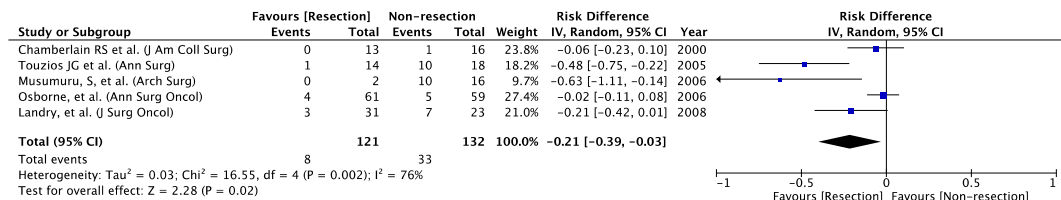

c. No significant difference was observed in the post-treatment complication rate.

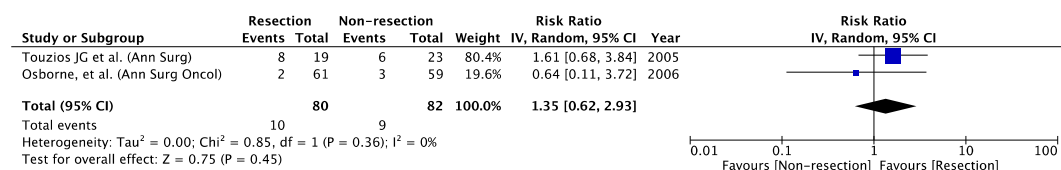

Fig. 9 Meta-analyses of the 5-year survival rate for patients receiving chemotherapy after hepatectomy.

- a. A meta-analysis of the 5-year survival rate for patients with colorectal cancer metastases to liver from 3 randomized phase III trials



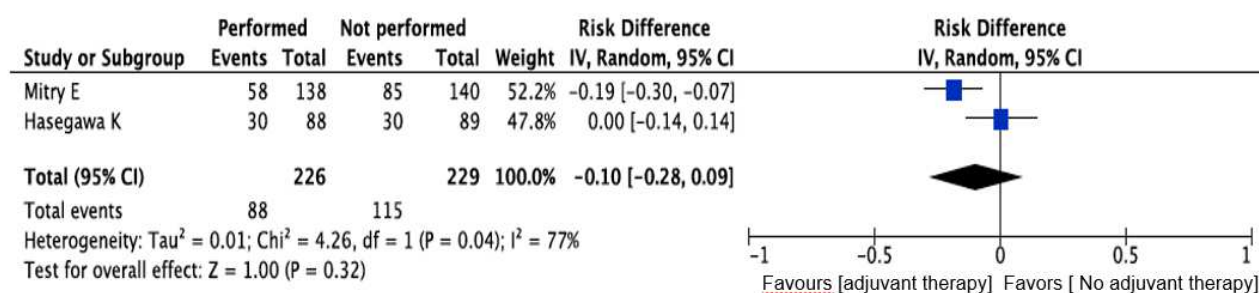

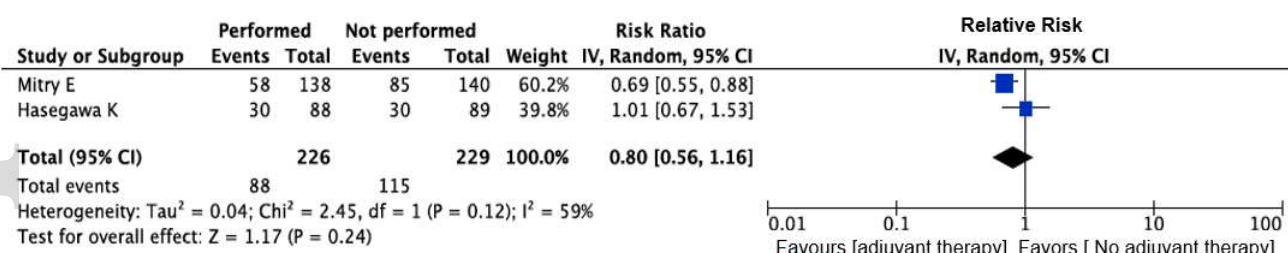

- b. A meta-analysis of 5-year survival rate for patients with gastric cancer metastases to liver from 5 retrospective cohort studies

